

# Journal of the Turkish Academy of Dermatology

# Volume: 17 Issue: 2 June 2023



### REVIEW

- Collagen Supplementation Defne Özkoca, Özge Aşkın; Istanbul, Turkey
  - **ORIGINAL ARTICLES**
- Bullous Skin Disorders and COVID-19 Pandemic Tuğba Kevser Üstünbaş Uzunçakmak, Sera Nur Yücesoy, Zekayi Kutlubay; Istanbul, Turkey
- Laser Therapy in Onychomycosis Nihal Altunışık, Dursun Türkmen, İmge Durmaz, Kübra Nur Özcan, Serpil Şener; Malatya, Muş, Tekirdağ, Turkey
- Hurley Stages and Hidradenitis Suppurativa Zeynep Altan Ferhatoğlu, Özkan Sever, Bilun Reşit, Burhan Engin; Istanbul, Turkey

### CASE REPORT

 Telangiectasia Macularis Eruptiva Perstans Nyoman Suryawati, Herman Saputra; Bali, Indonesia

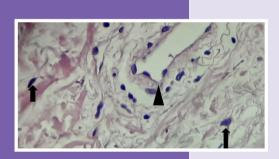

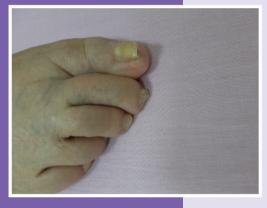

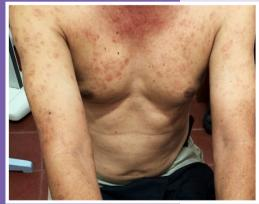







www.jtad.org



### **EDITORIAL BOARD**

### **Editors**

### Yalçın TÜZÜN, MD

Istanbul University-Cerrahpasa, Cerrahpasa Faculty of Medicine, Department of Dermatology, Istanbul, Turkey ORCID: 0000-0002-1949-7753 E-mail: yalcin.tuzun@jtad.org

### Server SERDAROĞLU, MD

Istanbul University-Cerrahpasa, Cerrahpasa Faculty of Medicine, Department of Dermatology, Istanbul, Turkey ORCID: 0000-0003-2239-9430 E-mail: server.serdaroglu@jtad.org

### **Advisory Board**

### Algün POLAT EKİNCİ, MD

Istanbul University, Istanbul Faculty of Medicine, Department of Dermatology, Istanbul, Turkey

### Arun C INAMADAR, Prof. MD

FRCP, (Edinburgh), Department of Dermatology, Allied Health Sciences, BLDE University, Karnataka, India

### Arzu KILIÇ, MD

Balikesir University Faculty of Medicine Training and Research Hospital, Clinic of Dermatology, Balikesir, Turkey

### Asena Çiğdem DOĞRAMACI, MD

Mustafa Kemal University Faculty of Medicine, Department of Dermatology, Hatay, Turkey

### Ayşe Serap KARADAĞ, Prof. MD

Istanbul Arel University Faculty of Medicine, Department of Dermatology; Memorial Health Group Atasehir and Sisli Hostpital, Clinic of Dermatology, Istanbul, Turkey

### Başak YALÇIN, MD

Ankara Yildirim Beyazit University Faculty of Medicine, Ankara City Hospital, Clinic of Dermatology, Ankara, Turkey

### Bilal DOĞAN, MD

Maltepe University Faculty of Medicine Hospital, Department of Dermatology, Istanbul, Turkey

### Burhan ENGİN, MD

Istanbul University-Cerrahpasa, Cerrahpasa Faculty of Medicine, Department of Dermatology and Venereology, Istanbul, Turkey

### Cemal BİLAÇ, Assoc. Prof.

Manisa Celal Bayar University Faculty of Medicine, Hafsa Sultan Hospital, Clinic of Dermatology, Manisa, Turkey

### Demet KARTAL, MD

Erciyes University Faculty of Medicine, Department of Dermatology, Kayseri, Turkey

### Didem DİDAR BALCI, MD

University of Health Sciences Turkey, Izmir Tepecik Training and Research Hospital, Clinic of Dermatology, Izmir, Turkey

### Dilek BAYRAMGÜRLER, MD

Kocaeli University Faculty of Medicine, Department of Dermatology, Izmit, Turkey

### Eckart HANEKE, MD

Inselspital University of Berne, Department of Dermatology, Bern, Switzerland; Dermatology Practice Dermaticum Freiburg, Germany; Centro der Dermatología Epidermis, Instituto CUF Senhora da Hora, Matosinhos, Porto, Portugal; Department of Dermatology, University Hospital Ghent, Gent, Belgium

### Emel BÜLBÜL BAŞKAN, Prof. MD

Bursa Uludag University Faculty of Medicine, Department of Dermatology, Bursa, Turkey

### Emel ÇALIKOĞLU, Prof. MD

Dokuz Eylul University Faculty of Medicine, Department of Dermatology, Izmir, Turkey

### Evren ODYAKMAZ DEMİRSOY, MD

Kocaeli University Faculty of Medicine, Department of Dermatology, Kocaeli, Turkey

### Fatma AYDIN, Prof. MD

Ondokuz Mayis University Faculty of Medicine, Department of Dermatology, Samsun, Turkey

### Fatma Pelin CENGIZ, Assoc. Prof.

Bezmialem Vakif University Faculty of Medicine, Department of Dermatology, Istanbul, Turkey

### Giuseppe ARGENZIANO, MD

University of Campania, Department of Dermatology; University of Campania Faculty of Medicine, Department of Dermatology, Naples, Italy

### Hasan YAZICI, MD

Istanbul University-Cerrahpasa, Cerrahpasa Faculty of Medicine, Department of Rheumatology, Istanbul, Turkey

### Kenan AYDOĞAN, Prof. MD

Bursa Uludag University Faculty of Medicine, Department of Dermatology, Bursa, Turkey

### Mehmet Ali GÜRER, Prof. MD

Gazi University Faculty of Medicine, Department of Dermatology Ankara, Turkey

### Murat BORLU, Prof. MD

Erciyes University Faculty of Medicine, Department of Dermatology, Kayseri, Turkey

### Mustafa Ş. ŞENOCAK, Prof. PhD

Istanbul University-Cerrahpasa, Cerrahpasa Faculty of Medicine, Istanbul, Turkey

### Müge Güler ÖZDEN, Prof. MD Ondokuz Mayis University Faculty of Medicine,

Department of Dermatology, Samsun, Turkey

### Müzeyyen GÖNÜL, MD

Ankara Numune Training and Research Hospital, Clinic of Dermatology, Ankara, Turkey

### Nazan EMİROĞLU, MD

Bezmialem Vakif University Faculty of Medicine, Department of Dermatology, Istanbul, Turkey

### Necmettin AKDENİZ, Prof. MD

Memorial Healthcare Group, Sisli and Atasehir Hospitals, Clinic of Dermatology Istanbul, Turkey



Publisher Contact Address: Molla Gürani Mah. Kaçamak Sk. No: 21/1 34093 İstanbul, Turkey Phone: +90 (212) 621 99 25 Fax: +90 (212) 621 99 27 E-mail: info@galenos.com.tr/yayin@galenos.com.tr Web: www.galenos.com.tr Publisher Certificate Number: 14521

Online Publishing Date: June 2023 E-ISSN: 1307-394X International scientific journal published quarterly.



### **EDITORIAL BOARD**

Nida KAÇAR, MD

Pamukkale University Faculty of Medicine, Department of Dermatology, Denizli, Turkey

Nilgün ŞENTÜRK, MD Ondokuz Mayis University Faculty of Medicine, Department of Dermatology, Samsun, Turkey

Özge AŞKIN, MD Istanbul University-Cerrahpasa, Cerrahpasa Faculty of Medicine, Department of Dermatology, Istanbul, Turkey

Selda Pelin KARTAL, Prof. MD

University of Health Sciences Turkey, Ankara Diskapi Yildirim Beyazit Training and Research Hospital, Clinic of Dermatology, Ankara, Turkey

Perihan ÖZTÜRK, MD Kahramanmaras Sutcu Imam University Faculty of Medicine, Department of Dermatology, Kahramanmaras, Turkey

Ronni WOLF, MD Assoc. Clin. Prof. of Dermatology Emeritus the School of Medicine, Hebrew University and Hadassah, Jerusalem, Israel

Savaş YAYLI, MD Karadeniz Technical University Faculty of Medicine, Department of Dermatology, Trabzon, Turkey

Serap GÜNEŞ BİLGİLİ, MD Van Yuzuncu Yil University Faculty of Medicine, Department of Dermatology, Van, Turkey

Serap ÖZTÜRKCAN, MD Manisa Celal Bayar University Faculty of Medicine, Department of Dermatology, Manisa, Turkey Serap UTAŞ, Prof. MD Fulya Acibadem Hospital, Clinic of Dermatology, Istanbul, Turkey

Server SERDAROĞLU, Prof. MD Istanbul University-Cerrahpasa, Cerrahpasa Faculty of Medicine, Department of Dermatology, Istanbul, Turkey

Sibel DOĞAN, Assoc. Prof. Hacettepe University Faculty of Medicine, Department of Dermatology, Ankara, Turkey

Ülker GÜL, Prof. MD University of Health Sciences Turkey, Gulhane Faculty of Medicine, Department of Dermatology, Ankara, Turkey

Ümit TÜRSEN, Prof. MD Mersin University Faculty of Medicine, Department of Dermatology, Mersin, Turkey

Varol L. AKSUNGUR, MD Cukurova University Faculty of Medicine, Department of Dermatology, Adana, Turkey

Zekayi KUTLUBAY, MD Istanbul University-Cerrahpasa, Cerrahpasa Faculty of Medicine, Department of Dermatology, Istanbul, Turkey

Zeynep ALTAN FERHATOĞLU, MD Istanbul University-Cerrahpasa, Cerrahpasa Faculty of Medicine, Department of Dermatology, Istanbul, Turkey

English Language Editor Galenos Publishing House



### **AIM AND SCOPE**

Journal of the Turkish Academy of Dermatology is a refereed publication designed to provide reference and up-to-date information needs of the international dermatologic community. This journal was created in an effort to explore the educational potential of distributed hypermedia served via the World Wide Web. The official organ of the Society of Academy of Cosmetology and Dermatology in Turkey, "Journal of the Turkish Academy of Dermatology" is attempting to improve the way in which information is transferred and accessed. In addition, access to PubMed reference numbers is enabled. The journal is published quarterly in March, June, September and December.

# The journal is indexed in Turkey Citation Index, EBSCO, Index Copernicus, Gale and J-Gate.

Authors who have a new concept for on-line presentation are invited to contact the Editors to initiate a dialog.

Processing and publication are free of charge with Journal of the Turkish Academy of Dermatology. No fees are requested from the authors at any point throughout the evaluation and publication process. All manuscripts must be submitted via the online submission system which is available through the journal's web page.

### Subscription / Permissions / Advertisement

Free full-text manuscripts are available online at jtad.org. Applications for copyright permissions and announcements should be made to Editorial office.

This work is licensed under a Creative Commons Attribution-NonCommercial-NoDerivatives 4.0 International License.

### **Copyright Statement**

Society of Academy of Cosmetology and Dermatology owns the royalty and national and international copyright of all content published in the journal. Other than providing reference to scientific material, permission should be obtained from Society of Academy of Cosmetology and Dermatology for electronic submission, printing, distribution, any kind of reproduction and reutilization of the materials in electronic format or as printed media.

### **Material Disclaimer**

The author(s) is (are) responsible for the articles published in the Journal of the Turkish Academy of Dermatology. The editor, editorial board and publisher do not accept any responsibility for the articles.

### **Open Access Policy**

This journal provides immediate open access to its content on the principle that making research freely available to the public supports a greater global exchange of knowledge.

Open Access Policy is based on the rules of the Budapest Open Access Initiative (BOAI) http://www.budapestopenaccessinitiative.org/. By "open access" to peer-reviewed research literature, we mean its free availability on the public internet, permitting any users to read, download, copy, distribute, print, search, or link to the full texts of these articles, crawl them for indexing, pass them as data to software, or use them for any other lawful purpose, without financial, legal, or technical barriers other than those inseparable from gaining access to the internet itself. The only constraint on reproduction and distribution, and the only role for copyright in this domain, should be to give authors control over the integrity of their work and the right to be appropriately acknowledged and cited.

### Publisher Corresponding Address

### Galenos Yayınevi Tic. Ltd. Şti.

Address: Molla Gürani Mah. Kaçamak Sk. No: 21, 34093 Fındıkzade-İstanbul-Turkey **Phone:** +90 212 621 99 25 **Fax:** +90 212 621 99 27

E-mail: info@galenos.com.tr





### **INSTRUCTIONS TO THE AUTHORS**

### Coverage of Journal of the Turkish Academy of Dermatology

The journal is created with a general concept to accommodate the coverage of topics of current concern where accepted articles regularly cover:

**Continuing Medical Education:** Substantial educational articles presenting core information for the continuing medical education of the practicing dermatologist.

**Original Articles:** Original in-depth epidemiological studies or clinical and investigative laboratory research articles.

Case Reports: Brief individual case reports of unusual interest.

**Correspondence:** Brief letters to the editor that comment on previous articles or that involve brief case presentations.

### **Editorial Policies**

Journal of the Turkish Academy of Dermatology is a refereed journal. Original manuscripts will be considered for publication. Information that has been published or is being considered for publication elsewhere will not be accepted. Manuscripts that appear to meet the goals of the Journal will be reviewed by two independent reviewers before a decision is made on publication.

All submissions must be accompanied by a signed statement of scientific contributions and responsibilities of all authors and a statement declaring the absence of conflict of interests. Any institution, organization, pharmaceutical or medical company providing any financial or material support, in whole or in part, must be disclosed in a footnote (ICMJE Disclosure Form for Potential Conflict of Interest(s)).

Manuscript format must comply with the ICMJE-Recommendations for the Conduct, Reporting, Editing and Publication of Scholarly Work in Medical Journals (updated in December 2018- http://www.icmje.org/icmjerecommendations).

The presentation of Original Researches and Reviews must be designed in accordance with trial reporting guidelines: randomized study-CONSORT, observational study-STROBE, study on diagnostic accuracy-STARD, systematic reviews and meta-analysis PRISMA, animal experimental studies-ARRIVE, nonrandomized behavioural and public health intervention studies-TREND.

Experimental, clinical and drug studies requiring approval by an ethics committee must be submitted to the Journal of the Turkish Academy of Dermatology with an ethics committee approval report confirming that the study was conducted in accordance with international agreements and the Declaration of Helsinki (revised 2013) (https://www.wma.net/policies-post/wma-declaration-of-helsinki-ethical-principles-for-medical-research-involving-human-subjects/). The approval of the ethics committee and the presence of informed consent given by the patients should be indicated in the Materials and Methods section. In experimental animal studies, the authors should indicate that the procedures followed are in accordance with animal rights as per the Guide for the Care and Use of Laboratory Animals (http://oacu.od.nih.gov/regs/guide/guide.pdf) and they should obtain animal ethics committee approval.

Authors must provide disclosure/acknowledgment of financial or material support, if any was received, for the current study.

If the article includes any direct or indirect commercial links or if any institution has provided material support to the study, authors must state in the cover letter that they have no relationship with the commercial product, drug, pharmaceutical company, etc. concerned; or specify the type of relationship (consultant, other agreements), if any.

### Style

Manuscripts should conform to acceptable language usage. Abbreviations must be limited primarily to those in general usage. Generic names must be used. If a trade name is included, it should follow the generic name in parentheses the first time mentioned. Thereafter, generic names only should be used. Weights and measurements should be expressed in metric units, and temperatures in degrees centigrade.

Items may link back to the primary manuscript path or link to additional supplemental content.

All manuscripts submitted to the journal are screened for plagiarism using the 'iThenticate' software.

### **Preparation of Manuscripts**

By submitting your article for publication, you grant Journal of the Turkish Academy of Dermatology the copyright to reproduce that work and associated images in electronic format (on the Internet or as a CD-ROM version of the Internet site) or in paper format derived from the on-line work. Otherwise the author still retains copyright to the written material and any associated images.

Original articles may be submitted in English. Send your manuscript in digital format in simple text, Microsoft Word, or RTF to the Editors. The Journal uses the accepted standard scientific format:

### GENERIC FORMAT

the title page Title: Authors: Affiliations: Keywords: CONTACT the body of the manuscript Abstract: I:Introduction II:Methods III:Results **IV:Conclusions** References the appendices FIGURE LEGENDS TABLES



### **INSTRUCTIONS TO THE AUTHORS**

**References:** Reference citations within the article should be noted with square brackets following punctuation like this [2, 3, 4]. If necessary one may also place a citation in the middle of a sentence (The sentence may need to pinpoint the citation to a specific comment [5] and not link it to the subsequent remarks.) In the reference section, list the references by a simple number at the start of a line, followed by a period and space. Use the citation format of PubMed, including the PMID number:

### **References:**

Mareledwane NG. A randomized, open-label, comparative study of oral doxycycline 100 mg vs. 5% topical benzoyl peroxide in the treatment of mild to moderate acne vulgaris. Int J Dermatol 2006; 45: 1438-1439. PMID: 17184250

Doger FK, Dikicioglu E, Ergin F, Unal E, Sendur N, Uslu M. Nature of cell kinetics in psoriatic epidermis. J Cutan Pathol 2007; 34: 257-263. PMID: 17302610

**Book:** - Monsel G, Delaunay P, Chosidow O. Arthropods. In: Griffiths C, Barker J, Bleiker T, Chalmers R, Creamer D, editors. Rook's Textbook of Dermatology, 9th ed. Singapore: Blackwell Science; 2016. p. 32-34.

Tables and figures may be included in the document, and like images will need to be transferred as separate files, one file per table or figure. Unless

the tables are less than 420 px wide, they will be linked from the text rather than put in-line.

### Images

The extensive use of images is encouraged. The standard size for images is 768\*512 pixels. The journal may edits the images to make in-line representations that will be linked to the larger versions. Unless you have written permission from the patient, photographs should not be identifying. If facial images are to be used, please mask the eyes or in some way de-identify the image. Clinical photographs should be saved in medium JPEG compression format. Line drawings or tables should be in Compuserve GIF format. Please limit the width of any in-line material to 434 pixels. Please avoid spaces when numbering your images and use the extension to indicate the compression algorithm (e.g., figure1.jpg, figure2.gif, etc.). It would be helpful for you to indicate the appropriate location of your figures within your text. You may use square braces for these remarks. Please place these remarks on the line preceding the appropriate paragraph. Two figures will appear side-by-side above the indicated paragraph.

### HOW TO TRANSMIT YOUR WORK TO THE JOURNAL

The core text material should be submitted via the online article system from the link below:

https://www.journalagent.com/jtad/



# CONTENTS

### REVIEW

37 Collagen Supplementation Defne Özkoca, Özge Aşkın; Istanbul, Turkey

### **ORIGINAL ARTICLES**

- 41 The Management of Autoimmune Bullous Skin Disorders in the Era of COVID-19 Pandemic: A Single Center, Retrospective, Cross-sectional Study Tuğba Kevser Üstünbaş Uzunçakmak, Sera Nur Yücesoy, Zekayi Kutlubay; Istanbul, Turkey
- **46 Q-switched 1064 nm Nd:YAG Laser Therapy in Onychomycosis** Nihal Altunışık, Dursun Türkmen, İmge Durmaz, Kübra Nur Özcan, Serpil Şener; Malatya, Muş, Tekirdağ, Turkey
- 50 Retrospective Evaluation of Patients Diagnosed with Hidradenitis Suppurativa According to Hurley Stages Zeynep Altan Ferhatoğlu, Özkan Sever, Bilun Reşit, Burhan Engin; Istanbul, Turkey

### **CASE REPORT**

54 Telangiectasia Macularis Eruptiva Perstans: a Case Report and Review Literature Nyoman Suryawati, Herman Saputra; Bali, Indonesia DOI: 10.4274/jtad.galenos.2023.42714 J Turk Acad Dermatol 2023;17(2):37-40

# **Collagen Supplementation**

### Defne Özkoca, DÖzge Aşkın

Istanbul University-Cerrahpasa, Cerrahpasa Medical Faculty, Department of Dermatology and Venereology, Istanbul, Turkey

### ABSTRACT

The use of nutritional supplements for antiaging purposes has been rising in the past decade. Collagen is one of the most prevalent proteins in the human body. Aging is a multifactorial process; and the thinning and sagging of the skin is due to the loss of collagen and elastin fibers. Oral collagen supplementation, via collagen dipeptides and tripeptides triggers neocollagenesis. Therefore there is a rise in the market of collagen supplementation recently. This review article dwells on the biochemistry and sources of collagen as well as the recent studies about collagen supplementation.

Keywords: Anti-aging, Collagen, Supplementation

### Introduction

Skin homeostasis is affected by nutrition. The use of nutritional supplements for antiaging purposes has been rising in the past decade and the estimated market value for nutritional supplementation in 2025 is 60 billion Turkish liras. Although the demand has been rising, enough evidence for the use of oral collagen supplementation in anti-aging is still lacking [1].

### **Biochemistry of Collagen**

Collagen is one of the most prevalent proteins in the human body. It compromises one third of the human protein component, three quarters of the dry weight of human skin; and it is the most abundant component of the extracellular matrix. Collagen is a protein that is unique for its sturcture: Three polipeptide strands forming a helix [2]. Gelatin is a product that is produced when collagen is denatured by heat. Gelatin is used as a part of traditional medicine in Europe and China. Collagen hydrosylates, peptides of varying lengths, are produced by the further hydrolisis of gelatin. Collagen hydrosylates can be easily formulated into liquid drinks and jelly sticks due to its lower molecular weight and higher water solubility. In the human body, the collagen hydrosilates are further divided into dipeptides and tripeptides, which are resistant to degradation and are bioactive. The dipeptide and tripeptide degradation products of collagen are found in the human blood stream after oral collagen hydrosilate intake. Previously, animal studies have shown that these dipeptides are incorporated to the skin for two weeks. Furthermore, *in vitro* studies have demostrated that the ingestion of collagen hydrosilates induces mRNA transciption and translation of the protein and thus the collagen synthesis. Besides, it promotes anti-oxidative activity within the cells. Dipeptides induce chemotaxis, cell proliferation and the production of hyaluronic acid by fibroblasts. Thus, oral collagen supplementation has a potential therapeutic value for aging since it helps to produce stronger collagen fibers [1].

### Aging

Aging is a multifactorial process. The reduction and repositioning of adipose tissue, bone remodelling and decreased production of collagen contribute to aging [3]. Histologically, aged skin shows abnormally deposited amorphous elastin fragments and fragmented collagen. The aged skin is lax, rough, shallow and has decreased elasticity [4]. First signs of dermal aging are shown in the human



Address for Correspondence: Defne Özkoca MD, Istanbul University-Cerrahpasa, Cerrahpasa Medical Faculty, Department of Dermatology and Venereology, Istanbul, Turkey

Phone: +90 536 656 10 00 E-mail: defneozkoca@yahoo.com ORCID ID: orcid.org/0000-0002-4211-2276 Received: 12.01.2022 Accepted: 13.02.2023

CODE Licensed under a Creative Commons Attribution-NonCommercial-NoDerivatives 4.0 (CC BY-NC-ND) International License.

body around 30 years of age. Fine wrinkles ocur around the eyes and the mouth. The thinning and sagging of the skin is due to the loss of collagen and elastin fibers [5]. Oral collagen supplementation, via collagen dipeptides and tripeptides triggers neocollagenesis [1].

### **Sources of Collagen**

The most commonly used source of collagen are the bovine and porcine sources. The age of the animal effectes the solubility of collagen obtained. Collagen of older animals are less soluble than that of the younger animals. The technology for acquiring collagen has been advancing as well. Bovine collagen, extracted as gelatin from the bovine bone, was used in the treatment of osteoarthitis previously. However, due to the increasing risk of bovine encephalopathy the use of this source has diminished. As a result the search for other sources of collagen began, which include vegetable source, algea and marine organisim including the fish [6].

The use of marine organisms is preferred in the cosmetic industry as a source of collagen. The marine organisms from which collagen can be extracted are jellyfish, sponges, seaurchin, octopus, cod, salmon and marine mammals. The biocompatibility and amino acid content of marine collagen is similar to that of bovine collagen. Yet, it has a lower molecular weight, is more soluble and has a lower potential for contamination or inflammatory reactions. In addition to these, type 1 collagen is more abundant in marine sources. The previous uses of marine collagen in the cosmetic industry were would healing, antimicrobial protection, prevention of loss of heat and humidity from the injured tissues [7,8]. The only limitation of the use of marine collagen is its possible contamination with heavy metals [9].

Previous Studies Regarding the Use of Oral Collagen Supplementation in Human Subjects

### **Collagen Hydrosilates**

In 2006, Lee et al. [10] investigated the use of collagen hydrosilate in pressure ulcers with 89 patients. Each patient either received 15 g oral collagen three times daily or placebo. The investigators concluded that collagen hydrosilates were effective in the treatment of pressure ulsers compared to placebo [10].

Proksch et al. [11] investigated the use of 2.5 g oral bioactive collagen product use daily for the treatment of eye wrinkles in 116 healthy females. As a result of daily collagen use, procollagen type 1 and elastin has increased within the skin. There was a significant reduction in the periorbital wrinkles after the daily use of collagen hydrosilate. A year after, Proksch et al. [12] investigated the use of porcine collagen for impro ving skin elasticity. Sixty-nine females with dry forearm skin were divided into three groups of equal participants. The first group received 2.5 g oral daily porcine collagen hydrosilate, the second group received 5 g oral porcine collagen

hydrosilate and the third group was the placebo group. The authors concluded that daily use of porcine collagen hydrosilates (2.5 g or 5 g) were effective in improving the skin quality and elasticity [11,12]. In 2014, Yoon et al. [13] compared the use of oral 2 mg astaxhantin and 3 g fish collagen hydrosilate to placeboin 44 women with wrinkles. Skin elasticy and transepidermal water loss improved significantly with the use of collagen hydrosilates. The expression of procollagen type 1 mRNA increased and the expression of the matrix metalloproteinases decrased as a result of collagen ingestion [13].

Asserin et al. [14] compared the use of porcine collagen to that of fish collagen in 33 women with dry skin. Ten grams of fish collagen peptide, used daily was compared to 10 g porcine peptide used daily and the investigators report that fish collagen hydrosilate increased the skin moisture by 12 percent, whereas pig collagen hydrosilate increased the skin moisture by 28 percent. Asserin et al. [14] also compared the effect of fish collagen hydrosilates to placebo. They reported that the collagen density increased significantly and collagen fragmentation decreased significantly with the use of 10 g fish collagen hydrosilate daily compared to placebo [14].

Schunck et al. [15] gave 2.5 g porcine bioactive collagen peptide daily to 105 female patients with moderate cellulite. They reported a significant decrease in cellulite, reduced skin waviness and significantly improved dermal collagen density in women with normal weight. The effects were less pronounced in overwieght patients [15].

Genovese et al. [16] investigated the use of oral 50 mL blend of 5 g fish collagen bioactive peptides, hyaluronic acid, borage oil, N-acetylglucose amine and antioxidants on 120 healthy volunteers. They reported that skin elasticity improved significantly with the use of collagen [16].

### **Collagen Tripeptides**

Choi et al. [17] investigated the use of oral 3%, 15 g collagen tripeptide for the treatment of post-laser erythema and skin elasticity in 8 females that have recieved laser therapy. The authors reported that the collegen supplementation led to faster recovery of post-laser erythema and skin hydration starting at the third day of treatment; and increased skin elasticity by the 14<sup>th</sup> day of treatment [17]. In another study, Choi et al. [17] compared the use of oral 3%, 15 g collagen alone or along with vitamin C supplementation 500 mg dailiy in 24 female and 8 male patients with wrinkles. They concluded that daily collagen peptide supplementation improves skin elasticity and hydration; however, the synchronous intake of vitamin C supplementation does not enhance this effect [18].

### **Collagen Dipeptides**

Inoue et al. [19] investigated the use of oral fish collagen in 85 female patients for the improvement of facial skin moisture, elasticity,

wrinkles and roughness. They compared the use of collagen hydrosilates with low (0.5 mg) and high (10 mg) dipeptide content. The authors concluded that oral collagen hyrdosilate solutions with higher dipeptide content were superior to those with lower dipeptide content in the treatment of decreased skin moisture and elasticity, wrinkles and roughness due to aging [19].

Hexsel et al. [20] researched the efficacy of oral collagen supplementation in improving nail brittleness. Twenty-five patients with brittle nail syndrome received 2.5 g oral daily collagen supplementation for 24 weeks. Bioactive collagen peptides decreased the nail break rate by 42% and increased the nail growth rate by 12%. Eighty percent of the patients were satisfied with the results. Thus, oral collagen supplementation is effective in treating brittle nails [20].

### A Shift in Perspective: Marine Collagen Sources

Due the possible adverse effects faced with the use of bovine collagen sources, the resaerchers have shifted to a newer perspective and started investigating the marine sources [6]. Marine collagen peptides have high homology to human collagen, they are safe, stable, highly biocompatable and have high bioavalibility through the gastrointestinal tract. However, due to the increased hydroxyproline levels in collagen, marine sources have the potential of causing higher oxidative stress. Besides, they can activate innate immune response through the activation of neutrophils and macrophages via the toll-like receptors which leads to NADPH activation and the production of reactive oxygen species [21].

De Luca et al. [21] investigated the use of marine collagen peptides acquired from the fish skin on the skin quality in 41 healthy volunteers. Each participant received marine collagen peptides combined with coenzyme Q, grape skin extract, seleinum and luteolin. Skin properties such as the moisture, elasticity, sebum production, and biological age were assed subjectively; and the ultrasonic markers such as the epidermal/dermal thickness and acoustic density were assesed objectively. The authors concluded that marine collagen peptides improved the skin properties measured by both objective and subjective parameters. Furthermore, the addition of plant derived antioxidants (coenzyme Q, grape skin extract, selenium and luteolin) were beneficial in reducing the oxidative stress. Thus, the combination of marine collagen peptides with the skin targeting anti-oxidants is effective and safe for improving skin properties [21].

Costa et al. [22] investigated the use of marine collagen for improving skin wrinkles in male patients. Forthy-seven male pateints received two tablets of the following content: marine protein (105 mg), vitamin C (27 mg), grape seed extract (13.75 mg), zinc (2 mg), and tomato extract (14.38 mg) every day for 180 consecutive days. As

a result of the treatment, the facial erythema and pH decreased significantly, skin hydration increased significantly and the dermal density measured by ultrasound increased significantly. Thus, marine collagen supplement containing biomarine complex, vitamin C, grape seed extract, zinc, and tomato extract was effective in improving skin quality in men [22].

An animal study on hairless mice has previously shown that collagen hydrosilates derived from the type 1 collagen in the fish skin, promoted the recovery of collagen fibers from degraded collagen and enhanced the formation of normal elastic fibers rather than the abnormal elastic fibers which were due to the solar elastosis due the ultraviolet B damage. This effect was caused by the reduction of matrix metalloproteinases which degrade collagen and gelatins. This reduces skin wrinkling and transepidermal water loss; and increases skin elasticty and hydration. Kim et al. [23] investigated the use of collagen hydrosilates derived from the sutchi catfish's skin (Pangasius hypophthalmus), with >15% tripeptide content in the treatment of photoaged skin. Sixty-four female volunteers, ages ranging from 40 to 60 years received 1g low molecular weight collagen hydrosilate daily for 12 weeks. The authors concluded that the skin hydration and elasticity were significantly higher and wrinkling was less pronounced in the treatment group than in the placebo group. Thus, the low molecular weigh collagen peptides obrtained from sutchi catfish can be used as a supplement for improving skin hydration, elasticity and wrinkling [23].

Sangsuwan and Asawanonda [24] conducted a study about the use of oral collagen supplement obtained from the fish scale and skin. Thirty-six post menopausal female patients were randomized into two groups, the first group received 5 g oral collagen hydrosilate derived from fish skin and scale; the second group received placebo. Authors reported that the skin elasticity of the cheeks (representing the sun exposed areas) imporved significantly after using the collagen supplementation for 4 weeks. Furthermore, the effects continued 4 weeks after the supplementation was discontinued [24].

Some other studies regarding the use of marine derived collagen were performed using enzymatic hydrolysis as well. It was shown that commercially available fish type I collagen hydrolysate from amino collagen (Meiji Seika, Tokyo, Japan) improved skin hydration in 25 female Japanese patients after using for 6 weeks. Collagen peptides stabilized orthosilicic acids rejuvenised the skin and caused no side effects, hypersensitiy or systemic symptoms. Marine sponge collagen also rejuvenised the skin via increasing cell proliferation and photoprotection [25]. Other uses of marine organism include the uses in skin regenerative medicine such as wound healing, prevention of biofilm formation and bacterial contamination [26].

### **Ethics**

Peer-review: Internally peer-reviewed.

### Authorship Contributions

Surgical and Medical Practices: D.Ö., Ö.A., Concept: D.Ö., Ö.A., Data Collection or Processing: D.Ö., Ö.A., Analysis or Interpretation: D.Ö., Ö.A., Literature Search: D.Ö., Ö.A., Writing: D.Ö., Ö.A.

**Conflict of Interest:** No conflict of interest was declared by the authors.

**Financial Disclosure:** The authors declared that this study received no financial support.

### References

- Choi FD, Sung CT, Juhasz ML, Mesinkovsk NA. Oral Collagen Supplementation: A Systematic Review of Dermatological Applications. J Drugs Dermatol 2019;18:9-16.
- Shoulders MD, Raines RT. Collagen structure and stability. Annu Rev Biochem 2009;78:929-958.
- Felix Bravo B, Bianco S, de Bastos JT, Luiz Lopes F, Alcala Gelpi B, Gonçalves Bravo L. Analysis of the Columellar-Labial Angle in Perioral Aging. Aesthet Surg J 2021;41:NP255-NP259.
- Langton AK, Ayer J, Griffiths TW, Rashdan E, Naidoo K, Caley MP, Birch-Machin MA, O'Toole EA, Watson REB, Griffiths CEM. Distinctive clinical and histological characteristics of atrophic and hypertrophic facial photoageing. J Eur Acad Dermatol Venereol 2021;35:762-768.
- Lephart ED, Naftolin F. Menopause and the Skin: Old Favorites and New Innovations in Cosmeceuticals for Estrogen-Deficient Skin. Dermatol Ther (Heidelb) 2021;11:53-69.
- 6. Lupu MA, Gradisteanu Pircalabioru G, Chifiriuc MC, Albulescu R, Tanase C. Beneficial effects of food supplements based on hydrolyzed collagen for skin care (Review). Exp Ther Med 2020;20:12-17.
- Silva TH, Moreira-Silva J, Marques AL, Domingues A, Bayon Y, Reis RL. Marine origin collagens and its potential applications. Mar Drugs 2014;12:5881-5901.
- Vollmer DL, West VA, Lephart ED. Enhancing Skin Health: By Oral Administration of Natural Compounds and Minerals with Implications to the Dermal Microbiome. Int J Mol Sci 2018;19:3059.
- Meghea A, Murariu A, Tanase C and Codorean E: Heavy metals contamination of commercial fish foodstuff - potential health risks on human consumers. EEMJ 2009;8:233-236.
- Lee SK, Posthauer ME, Dorner B, Redovian V, Maloney MJ. Pressure ulcer healing with a concentrated, fortified, collagen protein hydrolysate supplement: a randomized controlled trial. Adv Skin Wound Care 2006;19:92-96.
- 11. Proksch E, Segger D, Degwert J, Schunck M, Zague V, Oesser S. Oral supplementation of specific collagen peptides has beneficial effects on human skin physiology: a double-blind, placebo-controlled study. Skin Pharmacol Physiol 2014;27:47-55.
- 12. Proksch E, Schunck M, Zague V, Segger D, Degwert J, Oesser S. Oral intake of specific bioactive collagen peptides reduces skin wrinkles and increases dermal matrix synthesis. Skin Pharmacol Physiol 2014;27:113-119.

- 13. Yoon HS, Cho HH, Cho S, Lee SR, Shin MH, Chung JH. Supplementating with dietary astaxanthin combined with collagen hydrolysate improves facial elasticity and decreases matrix metalloproteinase-1 and -12 expression: a comparative study with placebo. J Med Food 2014;17:810-816.
- Asserin J, Lati E, Shioya T, Prawitt J. The effect of oral collagen peptide supplementation on skin moisture and the dermal collagen network: evidence from an ex vivo model and randomized, placebo-controlled clinical trials. J Cosmet Dermatol 2015;14:291-301.
- Schunck M, Zague V, Oesser S, Proksch E. Dietary Supplementation with Specific Collagen Peptides Has a Body Mass Index-Dependent Beneficial Effect on Cellulite Morphology. J Med Food 2015;18:1340-1348.
- Genovese L, Corbo A, Sibilla S. An Insight into the Changes in Skin Texture and Properties following Dietary Intervention with a Nutricosmeceutical Containing a Blend of Collagen Bioactive Peptides and Antioxidants. Skin Pharmacol Physiol 2017;30:146-158.
- Choi SY, Kim WG, Ko EJ, Lee YH, Kim BG, Shin HJ, Choi YS, Ahn JY, Kim BJ, Lee HJ. Effect of high advanced-collagen tripeptide on wound healing and skin recovery after fractional photothermolysis treatment. Clin Exp Dermatol 2014;39:874-880.
- Choi SY, Ko EJ, Lee YH, Kim BG, Shin HJ, Seo DB, Lee SJ, Kim BJ, Kim MN. Effects of collagen tripeptide supplement on skin properties: a prospective, randomized, controlled study. J Cosmet Laser Ther 2014;16:132-137.
- 19. Inoue N, Sugihara F, Wang X. Ingestion of bioactive collagen hydrolysates enhance facial skin moisture and elasticity and reduce facial ageing signs in a randomised double-blind placebo-controlled clinical study. J Sci Food Agric 2016;96:4077-4081.
- Hexsel D, Zague V, Schunck M, Siega C, Camozzato FO, Oesser S. Oral supplementation with specific bioactive collagen peptides improves nail growth and reduces symptoms of brittle nails. J Cosmet Dermatol 2017;16:520-526.
- De Luca C, Mikhal'chik EV, Suprun MV, Papacharalambous M, Truhanov AI, Korkina LG. Skin Antiageing and Systemic Redox Effects of Supplementation with Marine Collagen Peptides and Plant-Derived Antioxidants: A Single-Blind Case-Control Clinical Study. Oxid Med Cell Longev 2016;2016:4389410.
- 22. Costa A, Pegas Pereira ES, Assumpção EC, Calixto Dos Santos FB, Ota FS, de Oliveira Pereira M, Fidelis MC, Fávaro R, Barros Langen SS, Favaro de Arruda LH, Abildgaard EN. Assessment of clinical effects and safety of an oral supplement based on marine protein, vitamin C, grape seed extract, zinc, and tomato extract in the improvement of visible signs of skin aging in men. Clin Cosmet Investig Dermatol 2015;8:319-328.
- 23. Kim DU, Chung HC, Choi J, Sakai Y, Lee BY. Oral Intake of Low-Molecular-Weight Collagen Peptide Improves Hydration, Elasticity, and Wrinkling in Human Skin: A Randomized, Double-Blind, Placebo-Controlled Study. Nutrients 2018;10:826.
- 24. Sangsuwan W, Asawanonda P. Four-weeks daily intake of oral collagen hydrolysate results in improved skin elasticity, especially in sun-exposed areas: a randomized, double-blind, placebo-controlled trial. J Dermatolog Treat 2021;32:991-996.
- Lim YS, Ok YJ, Hwang SY, Kwak JY, Yoon S. Marine Collagen as A Promising Biomaterial for Biomedical Applications. Mar Drugs 2019;17:467.
- Ferrario C, Rusconi F, Pulaj A, Macchi R, Landini P, Paroni M, Colombo G, Martinello T, Melotti L, Gomiero C, Candia Carnevali MD, Bonasoro F, Patruno M, Sugni M. From Food Waste to Innovative Biomaterial: Sea Urchin-Derived Collagen for Applications in Skin Regenerative Medicine. Mar Drugs 2020;18:414.

## **ORIGINAL ARTICLE**

DOI: 10.4274/jtad.galenos.2023.57966 J Turk Acad Dermatol 2023;17(2):41-45

# The Management of Autoimmune Bullous Skin Disorders in the Era of COVID-19 Pandemic: A Single Center, Retrospective, Crosssectional Study

### 🛛 Tuğba Kevser Üstünbaş Uzunçakmak, 👁 Sera Nur Yücesoy, 👁 Zekayi Kutlubay

Istanbul University-Cerrahpasa, Cerrahpasa Faculty of Medicine, Department of Dermatology and Venereology, Istanbul, Turkey

### ABSTRACT

**Background:** Coronavirus disease-2019 (COVID-19), a serious pulmonary illness caused by the highlycontagious novel coronavirus, is a global pandemic. In this retrospective study, we aimed to demonstrate the COVID-19 prevelance and treatment course of the patients with bullous skin disorders.

**Materials and Methods:** A total of 151 patients with bullous skin disorders who admitted toour department between the dates of October 2019-October 2020 were enrolled in this study. The statistical analysis was performed with the SPSS-21.

**Results:** One hundred twenty five patients were taking systemic steroid treatments and 113 patients were under the treatment of adjuvant treatment including azathioprine (AZA), mycophenolate mofetil (MMF) and dapsone. Eighteen patients received a minimum of a twocure rituximab treatment, and 15 patients a minimum of a three-cure intravenous immunoglobulins (IVIG) treatment the year before the start of the pandemic. Only 4 of the 151 patients had a COVID-19 infection history where all of them experienced a mild disease without hospitalization.

**Conclusion:** As there is no consensus as to the immunosuppressive and biological treatments for autoimmune bullous diseases during the COVID-19 pandemic and we think that the maintenance of a systemic steroid treatment does not increase the incidence rate and the severity of the COVID-19 infection. The immunosuppressive agents including AZA and MMF should be discontinued for the COVID-19 infected patients since no data are showing their beneficial effect for the course of COVID-19 up until now. IVIG can be considered as a therapeutic option for the COVID-19-infected autoimmune bullous disease patients.

Keywords: Azathioprine, Bullous pemphigoid, Bullous skin disorders, Pemphigus vulgaris

### Introduction

Coronavirus disease-2019 (COVID-19), is a worldwide pandemic that usually manifests itself as a respiratory tract infection. The most common symptoms are fever, dyspnea, cough, and myalgia. A sore throat, diarrhea, a loss of taste and smell are among the other symptoms [1]. Although most patients develop mild symptoms, pneumonia and a multi-organ failure can also be seen especially in high-risk patients. The studies have shown that the male gender as well as having diabetes mellitus, cardiovascular disease, chronic obstructive pulmonary disease, and hypertension increase the risk of severe infections [2]. Bullous diseases are mucocutaneous blistering disorders in which systemic steroids and immunosuppressive drugs are used in the treatment. The most encountered bullous diseases are pemphigus vulgaris, pemphigus foliaceous, bullous



Address for Correspondence: Sera Nur Yücesoy MD, Istanbul University-Cerrahpasa, Cerrahpasa Faculty of Medicine, Department of Dermatology and Venereology, Istanbul, Turkey

Phone: +90 212 414 30 00 E-mail: syucesoy@ku.edu.tr ORCID ID: orcid.org/0000-0001-9170-4262 Received: 18.01.2023 Accepted: 11.04.2023

CODE Licensed under a Creative Commons Attribution-NonCommercial-NoDerivatives 4.0 (CC BY-NC-ND) International License.

pemphigoid, mucosal pemphigoid, dermatitis herpetiformis, epidermolysis bullosa acquisita, and linear immunoglobulin A (IgA) dermatosis. There are no clinical data that indicate whether the systemic steroids and immunosuppressive agents are safe during the COVID-19 pandemic. In this study, we aimed to demonstrate the COVID-19 prevalence among bullous patients in our clinic and the treatment process of those patients.

### **Materials and Method**

This study was conducted between October 2019 and October 2020 and one hundred fifty one patients diagnosed with a bullous disease at our bullous diseases outpatient clinic were included. The bullous disease diagnosis was made based on histopathology, direct immunofluorescence and ELISA results. The demographical and clinical features of all patients were noted. The treatment courses and prevalence of COVID-19 infections were retrieved from the medical records. The information of the patients who did not visit the clinic in the last 6 months was obtained via telephone calls. The patients with positive polymerase chain reaction (PCR) tests or computerized tomographies suggesting COVID-19 infection.

### **Statistical Analysis**

The statistical analysis was performed with SPSS-21. The descriptive statistic method and frequency analysis were used for the data distribution.

### **Ethical Statement**

Before commencement of the study, the approval was taken from Istanbul University-Cerrahpasa, Cerrahpasa Faculty of Medicine Clinical Research Ethics Committee (approval number: 151638, date: 17.11.2020).

### Results

The demographical and clinical data of the patients who participated in the study are listed in Table 1. Of the patients 122 (80.8%) were diagnosed with pemphigus vulgaris, 13 (8.6%) with bullous pemphigoid, 4 (2.6%) with pemphigus foliaceus, 4 (2.6%) with dermatitis herpetiformis, 3 (2%) with mucous membrane pemphigoid, 1 (0.7%) with pemphigus vegetans, 1 (0.7%) with linear IgA bullous dermatosis, 1 (0.7%) with epidermolysis bullosa acquisita, 1 (0.7%) with subcorneal pustular dermatosis, and 1 (0.7%) with paraneoplastic pemphigus. The mean age of the patients was 53, with 84 (55.6%) of them being females and the remaining 67 (44.4%) males. The average duration of the bullous disease was  $5.2\pm 3.9$  years. The number of patients visiting the clinic in the last 6 months was 94 (62.3%) while that of those not visiting 67 (37.7%). Of the 151 patients, 125 were taking systemic steroid treatments, 43 were receiving

methylprednisolone ≥16 mg/day. As for the treatment processes of the patients: of the 151 patients 26 did not receive any systemic steroid treatment, 104 patients who were on systemic steroid treatments were given a lower treatment dosage while 12 patients continued to receive the same dosage, 8 patients either started to receive steroid treatments or their treatment dosage was increased upon the occurrence of an active illness and one patient uncontrollably terminated the steroid treatment on his own. Moreover, of the 151 patients, 38 did not receive any adjuvant treatment, 93 were already receiving an adjuvant treatment and kept receiving it at the same dosage, and 10 terminated the treatment on their own. The adjuvant treatment dosage was reduced or discontinued for 9 patients, and one patient started to receive an adjuvant treatment due to active illness. Eighteen of the patients received a minimum of a two-cure rituximab treatment during last year, and another 15 patients a minimum of a three-cure intravenous immunoglobulins (IVIG) treatment in the last year. Of the 122 patients diagnosed with pemphigus vulgaris, 15 patients did not receive any systemic steroid treatment, 90 patients were given a treatment with a lower systemic

Table 1. Clinical characteristics of patients	
Characteristics	No (%)
Number of patients	151
Average duration of disease, years, mean (min-max)	5.2 (0.5-19.0)
Age of patients, years, mean (min-max)	53 (21.0-87.0)
Sex	
Female	84 (55.6)
Male	67 (44.4)
Subgroup of patients	
Pemphigus vulgaris	122 (80.8)
Pemphigus foliaceus	4 (2.6)
Pemphigus vejetans	1 (0.7)
Bullous pemphigoid	13 (8.6)
Dermatitis herpetiformis	4 (2.6)
Lineer IgA bullous dermatosis	1 (0.7)
Mucosal membrane pemphigoid	3 (2)
Subcorneal pustuler dermatosis	1 (0.7)
Paraneoplastic pemphigus	1 (0.7)
Epidermolysis bullosa	1 (0.7)
Patients having COVID-19 infection	4 (0.02)
Patients receiving steroid treatment	125 (82.7)
Patients receiving adjuvant treatment	113 (74.8)
Patients having history of rituximab treatment over the last year	18 (11.9)
Patients having history of IVIG treatment over the last year	15 (0.1)
min may: Minimum mayimum IgA: Immunoglobulin A. COVID	10. Communities

min-max: Minimum-maximum, IgA: Immunoglobulin A, COVID-19: Coronavirus disease-2019, IVIG: Intravenous immunoglobulins

steroid dosage and 10 continued to receive the same dosage while 6 patients were given a higher dosage, and finally, one patient terminated the treatment on his own. Only 4 of the 151 patients had a COVID-19 infection history where all of them experienced a mild disease with flu-like symptoms. The ages of COVID-19 infected patients were 38, 45, 49 and 52 respectively. All of the patients had pemphigus vulgaris and were taking methylprednisolone treatment greater than 16 mg/day when they were diagnosed with COVID-19. Three of those patients were taking azathioprine (AZA) 150 mg/day which was discontinued during COVID-19. Two of the patients had a history of 2-cure rituximab treatment in the last year and the other one received a 3-cure IVIG treatment in the last year. None of the patients required any hospitalization due to COVID-19.

### Discussion

The COVID-19 infection has emerged as a pandemic infection by the World Health Organization in March 2020 and the number of patients infected with COVID-19 is still on the increase worldwide. The emergence of the COVID-19 infection affected the management of several diseases, also autoimmune bullous skin diseases have been affected during this pandemic. Autoimmune bullous disorders are potentially life-threatening disorders that require long-term immunosuppressive and immunomodulatory therapies. The immunosuppressive treatments used for autoimmune bullous diseases including systemic steroids and steroid-sparing agents [rituximab, AZA, mycophenolate mofetil (MMF)] may potentially increase the risk of viral infections [3,4,5,6,7,8]. However, there is no consensus as to the safety of these treatments during the COVID-19 pandemic for the autoimmune bullous disease patients who are already receiving immunosuppressive and/or biologic treatments or who require a new treatment to control their active diseases. Among the autoimmune bullous diseases, the treatment of pemphigus vulgaris is more challenging since the need for an immunosuppressive treatment is inevitable.

Systemic steroids are the first line treatment for many autoimmune bullous diseases, especially for pemphigus vulgaris [9]. It is known that systemic steroids increase the risk of infection in a dosedependent manner. However, the current studies showed that the anti-inflammatory effects of systemic steroids may have a role in suppressing the cytokine storm in the COVID-19 infection via decreasing the pro-inflammatory cytokines [10,11,12,13]. These studies support that COVID-19 induced lung inflammation may benefit from systemic steroid treatment. As for autoimmune bullous disease treatment, Kasperkiewicz et al. [14] recommended that immunomodulatory therapy including systemic steroids should be continued if necessary. The patients should be informed about social distancing and hygiene rules. They also recommend that a prednisolone dosage of ≤10 mg/day can be continued for the autoimmune bullous patients infected with COVID-19. For the dosages of over 10 mg/day, they suggest that the dose be tapered following risk evaluations both for COVID-19 and autoimmune bullous diseases [14]. An abrupt cessation of systemic steroid treatments should be avoided due to the risk of adrenal insufficiency and the recurrence of an autoimmune bullous disease. In our clinic, one hundred twenty-five patients out of 151 autoimmune bullous disease patients were receiving systemic steroid treatments during the COVID-19 pandemic. The dose of the systemic steroid therapy was tapered for 104 patients properly. The dosage remained the same for twelve patients receiving less than 8 mg/day methylprednisolone. Three patients with the previous pemphigus vulgaris diagnosis were started a methylprednisolone dosage of over 16 mg/day due to the activation of their diseases. Three patients were diagnosed with pemphigus vulgaris during the pandemic and they started to receive a methylprednisolone dosage of over 24 mg/day. Two patients, one with a previous linear IgA dermatosis and one with an epidermolysis bullosa acquisita started to receive  $\geq$ 16 mg/day methylprednisolone due to the widespread activation of the disease.

Four patients who had a previous history of pemphigus vulgaris experienced the COVID-19 infection and diagnosis was made either with a PCR test or a computerized tomography while they were receiving a methylprednisolone dosage of  $\geq$ 16 mg/day. All experienced mild diseases with flu-like symptoms and the steroid therapy dose were tapered during and after the COVID-19 infection period without an abrupt cessation.

AZA and MMF are the first choices of a steroid-sparing treatment for the pemphigus vulgaris patients [9]. Although, there are limited data for the safety of AZA and MMF during the COVID-19 pandemic, Kasperkiewicz et al. [14] recommended the maintenance of these two agents unless patients were infected with COVID-19. The study performed by Russel et al. [11] showed that MMF may prove harmful during the COVID-19 infection. The study by Hormati et al. [15] showed that the AZA treatment did not decrease the severity of the COVID-19 infection. Similarly, Shakshouk et al. [16] suggested that the intake of these drugs be ceased in COVID-19-infected patients. The guidelines from the European Academy of Dermatology and Venereology states that AZA and MMF may increase the severity of the COVID-19 infection, and therefore the treatment with these two agents may be discontinued in patients with the diagnosis of COVID-19 [17]. In our clinic, we also discontinued the AZA therapy for the COVID-19-infected patients. Eighty-four patients who were already receiving adjuvant treatment with AZA or MMF remained at the same dosage.

Rituximab is a chimeric monoclonal IgG1 antibody targeting CD20 receptors on the mature B-cells. It is especially used for the recalcitrant pemphigus vulgaris cases when other treatments fail to control the disease and used for the patients who can not use systemic steroids due to their side effects or comorbidities [9]. Rituximab is associated with the activation of the hepatitis B virus, tuberculosis, and pneumocystis pneumonia [18]. It causes depletion in the B-cells in which the regeneration of B-cell immunity may take months. Therefore, Shakshouk et al. [16] pointed out that the generation of the COVID-19 specific plasma cells can be affected for the patients who were treated with rituximab especially in the last year. They recommended postponing the rituximab treatment as long as possible during the COVID-19 pandemic [16]. On the other hand, Schultz et al. [19] put forward the hypothesis that rituximab may decrease the severity of the COVID-19 infection via decreasing antiviral IgG which was shown to induce a lung injury. However, in an expert study, Kasperkiewicz et al. [14] recommended that the rituximab treatment be postponed during COVID-19 due to the risk of COVID-19-specific plasma cell suppression following rituximab. In our clinic, eighteen patients diagnosed with pemphigus vulgaris have received at least a two-cure rituximab treatment in the last year. Two of those patients were diagnosed with the COVID-19 infection after they received rituximab treatment. They had only mild symptoms, were treated with 5-day favipiravir, and did not require hospitalization [20].

Intravenous immunoglobulin (IVIG) is a biological agent that can be used for autoimmune bullous disease treatments. It is especially used for pemphigus vulgaris patients to maintain a long-term clinical remission [21]. Current studies showed that the IVIG treatment may have a place in the treatment of the COVID-19 infection via suppressing the cytokine storm [22,23,24]. Therefore, IVIG can be an option for patients with pemphigus vulgaris who necessitate treatment during the COVID-19 infection. The risk of thromboembolism should be kept in mind, non-etheless, since both IVIG and COVID-19 are associated with an increased risk of thromboembolism [25,26,27]. Fifteen patients received a minimum of a three-cure IVIG treatment in the last year in our clinic. One of the patients with pemphigus vulgaris had been treated with 3-cure IVIG treatment last year before having the COVID-19 infection. He had mild symptoms which improved following 5-day favipiravir treatment.

Dapsone, also known as diaminodiphenyl sulfone, is a drug that is widely used in autoimmune bullous diseases especially for bullous pemphigoid and mucosal membrane pemphigoid [28]. The current studies hypothesized that dapsone may have a role in the treatment of COVID-19 infection-induced cytokine storm via inhibiting neutrophil chemotaxis and signaling of certain interleukins including IL-1, IL-6, IL-8 [29,30]. Dapsone is not considered to increase the risk of infections, thus it may be continued or started in appropriate patients during the COVID-19 pandemic [14,15,16,17]. In our clinic, six patients with bullous pemphigoid and three patients with mucosal membrane pemphigoid were under treatment with dapsone 100 mg/day. One patient with bullous pemphigoid discontinued therapy on his own. None of the patients had documented COVID-19 infection.

### **Study Limitation**

The limited sample size of COVID-19 infected patients are the main limitation of this study.

### Conclusion

There is no consensus as to the immunosuppressive and biological treatments for autoimmune bullous diseases during the COVID-19 pandemic. Based on the results of our study, we think that the maintenance of a systemic steroid treatment does not increase the incidence rate and the severity of the COVID-19 infection. However, it should be noted that the number of the COVID-19 cases was limited. Although we did not observe any increment in the severity of the COVID-19 infection for patients who received the rituximab treatment in the last 1 year, we still recommend the rituximab treatment only for cases in which the benefit is greater than the risk of the COVID-19 infection. If possible, the treatment with AZA and MMF should be discontinued for the COVID-19 infected patients since the data showing their reliability during COVID-19 infection are limited. On the other hand, IVIG can be considered as a therapeutic option for the COVID-19-infected autoimmune bullous disease patients.

### Ethics

**Ethics Committee Approval:** Before commencement of the study, the approval was taken from Istanbul University-Cerrahpasa, Cerrahpasa Faculty of Medicine Clinical Research Ethics Committee (approval number: 151638, date: 17.11.2020).

Informed Consent: Retrospective study.

Peer-review: Externally peer-reviewed.

### Authorship Contributions

Surgical and Medical Practices: S.N.Y., T.K.Ü.U., Z.K., Concept: S.N.Y., T.K.Ü.U., Z.K., Design: S.N.Y., T.K.Ü.U., Z.K., Data Collection or Processing: S.N.Y., T.K.Ü.U., Z.K., Analysis or Interpretation: S.N.Y., T.K.Ü.U., Z.K., Literature Search: S.N.Y., T.K.Ü.U., Z.K., Writing: S.N.Y., T.K.Ü.U., Z.K.

**Conflict of Interest:** No conflict of interest was declared by the authors.

**Financial Disclosure:** The authors declared that this study received no financial support.

### **References**

- 1. Hui DS, I Azhar E, Madani TA, Ntoumi F, Kock R, Dar O, Ippolito G, Mchugh TD, Memish ZA, Drosten C, Zumla A, Petersen E. The continuing 2019-nCoV epidemic threat of novel coronaviruses to global health The latest 2019 novel coronavirus outbreak in Wuhan, China. Int J Infect Dis 2020;91:264-266.
- Xu L, Mao Y, Chen G. Risk factors for 2019 novel coronavirus disease (COVID-19) patients progressing to critical illness: a systematic review and meta-analysis. Aging (Albany NY) 2020;12:12410-12421.
- Gheisari M, Faraji Z, Dadras MS, Nasiri S, Robati RM, Moravvej H, Tehranchinia Z, Ghalamkarpour F, Namazi N, Nobari NN. Methylprednisolone pulse therapy plus adjuvant therapy for pemphigus vulgaris: an analysis of 10 years' experience on 312 patients. Dermatol Ther 2019;32:e13057.
- Kunisaki KM, Janoff EN. Influenza in immunosuppressed populations: a review of infection frequency, morbidity, mortality, and vaccine responses. Lancet Infect Dis 2009;9:493-504.
- Chiu HY, Chang CY, Hsiao CH, Wang LF. Concurrent cytomegalovirus and herpes simplex virus infection in pemphigus vulgaris treated with rituximab and prednisolone. Acta Derm Venereol 2013;93:200-201.
- Wei KC, Wang YH, Wang WH, Chen W. Fatal infection of Pneumocystis jiroveci pneumonia in a pemphigus patient treated with rituximab. J Eur Acad Dermatol Venereol 2017;31:e350-e351.
- Orlicka K, Barnes E, Culver EL. Prevention of infection caused by immunosuppressive drugs in gastroenterology. Ther Adv Chronic Dis 2013;4:167-185.
- O'Connor A, Qasim A, O'Moráin CA. The long-term risk of continuous immunosuppression using thioguanides in inflammatory bowel disease. Ther Adv Chronic Dis 2010;1:7-16.
- Gregoriou S, Efthymiou O, Stefanaki C, Rigopoulos D. Management of pemphigus vulgaris: challenges and solutions. Clin Cosmet Investig Dermatol 2015;8:521-527.
- Hasan SS, Capstick T, Ahmed R, Kow CS, Mazhar F, Merchant HA, Zaidi STR. Mortality in COVID-19 patients with acute respiratory distress syndrome and corticosteroids use: a systematic review and meta-analysis. Expert Rev Respir Med 2020;14:1149-1163.
- Russell B, Moss C, George G, Santaolalla A, Cope A, Papa S, Van Hemelrijck M. Associations between immune-suppressive and stimulating drugs and novel COVID-19-a systematic review of current evidence. Ecancermedicalscience 2020;14:1022.
- Abdollahimajd F, Shahidi-Dadras M, M Robati R, Dadkhahfar S. Management of Pemphigus in COVID-19 Pandemic Era; a Review Article. Arch Acad Emerg Med 2020;8:e51.
- Elmas ÖF, Demirbaş A, Türsen Ü, Atasoy M, Lotti T. Pemphigus and COVID-19: Critical overview of management with a focus on treatment choice. Dermatol Ther 2020;33:e14265.
- Kasperkiewicz M, Schmidt E, Fairley JA, Joly P, Payne AS, Yale ML, Zillikens D, Woodley DT. Expert recommendations for the management of autoimmune bullous diseases during the COVID-19 pandemic. J Eur Acad Dermatol Venereol 2020;34:e302-e303.
- Hormati A, Ghadir MR, Zamani F, Khodadadi J, Khodadust F, Afifian M, Aminnejad R, Ahmadpour S. Are there any association between COVID-19 severity and immunosuppressive therapy? Immunol Lett 2020;224:12-13.

- Shakshouk H, Daneshpazhooh M, Murrell DF, Lehman JS. Treatment considerations for patients with pemphigus during the COVID-19 pandemic. J Am Acad Dermatol 2020;82:e235-e236.
- 17. Guidance from the EADV Task Force Autoimmune Blistering Diseases during the COVID-19 pandemic. The EADV Task force Autoimmune Blistering Diseases supports patients and their families during this difficult period of COVID-19 pandemic and provides the following advices. Switzerland; 2020.
- 18. Gea-Banacloche JC. Rituximab-associated infections. Semin Hematol 2010;47:187-198.
- Schultz B, Pearson DR, Mansh M. Reply to "Treatment considerations for patients with pemphigus during the COVID-19 pandemic". J Am Acad Dermatol 2021;84:e59-e60.
- 20. Uzuncakmak TK, Özkoca D, Askin O, Kutlubay Z. Can rituximab be used in the treatment of pemphigus vulgaris during the COVID-19 pandemic? Dermatol Ther 2021;34:e14647.
- 21. Svecova D. IVIG therapy in pemphigus vulgaris has corticosteroid-sparing and immunomodulatory effects. Australas J Dermatol 2016;57:141-144.
- Cao W, Liu X, Bai T, Fan H, Hong K, Song H, Han Y, Lin L, Ruan L, Li T. High-Dose Intravenous Immunoglobulin as a Therapeutic Option for Deteriorating Patients With Coronavirus Disease 2019. Open Forum Infect Dis 2020;7:ofaa102.
- Gharebaghi N, Nejadrahim R, Mousavi SJ, Sadat-Ebrahimi SR, Hajizadeh R. The use of intravenous immunoglobulin gamma for the treatment of severe coronavirus disease 2019: a randomized placebo-controlled double-blind clinical trial. BMC Infect Dis 2020;20:786.
- Nguyen AA, Habiballah SB, Platt CD, Geha RS, Chou JS, McDonald DR. Immunoglobulins in the treatment of COVID-19 infection: Proceed with caution! Clin Immunol 2020;216:108459.
- Ammann EM, Jones MP, Link BK, Carnahan RM, Winiecki SK, Torner JC, McDowell BD, Fireman BH, Chrischilles EA. Intravenous immune globulin and thromboembolic adverse events in patients with hematologic malignancy. Blood 2016;127:200-207.
- Malas MB, Naazie IN, Elsayed N, Mathlouthi A, Marmor R, Clary B. Thromboembolism risk of COVID-19 is high and associated with a higher risk of mortality: A systematic review and meta-analysis. EClinicalMedicine 2020;29:100639.
- Boonyawat K, Chantrathammachart P, Numthavaj P, Nanthatanti N, Phusanti S, Phuphuakrat A, Niparuck P, Angchaisuksiri P. Incidence of thromboembolism in patients with COVID-19: a systematic review and metaanalysis. Thromb J 2020;18:34.
- Gürcan HM, Ahmed AR. Efficacy of dapsone in the treatment of pemphigus and pemphigoid: analysis of current data. Am J Clin Dermatol 2009;10:383-396.
- Altschuler EL, Kast RE. Dapsone, colchicine and olanzapine as treatment adjuncts to prevent COVID-19 associated adult respiratory distress syndrome (ARDS). Med Hypotheses 2020;141:109774.
- 30. Farouk A, Salman S. Dapsone and doxycycline could be potential treatment modalities for COVID-19. Med Hypotheses 2020;140:109768.

DOI: 10.4274/jtad.galenos.2023.37233 J Turk Acad Dermatol 2023;17(2):46-49

# Q-switched 1064 nm Nd:YAG Laser Therapy in Onychomycosis

### Nihal Altunışık<sup>1</sup>, Dursun Türkmen<sup>1</sup>, Dimge Durmaz<sup>2</sup>, Kübra Nur Özcan<sup>3</sup>, Serpil Şener<sup>1</sup>

<sup>1</sup>Inonu University Faculty of Medicine, Department of Dermatology, Malatya, Turkey <sup>2</sup>Mus Bulanık State Hospital, Clinic of Dermatology, Muş, Turkey <sup>3</sup>Tekirdağ Dr. Ismail Fehmi Cumalioglu City Hospital, Clinic of Dermatology, Tekirdağ, Turkey

### ABSTRACT

**Background:** Recently, laser therapy in onychomycosis has become an alternative treatment because it is a minimally invasive procedure and positive results can be obtained in a few sessions. Our aim in our study was to evaluate the results of Q-switched neodymium-doped yttrium aluminum garnet (Nd:YAG) laser in the treatment of patients followed up with the diagnosis of onychomycosis.

**Materials and Methods:** Twenty-six patients with a diagnosis of onychomycosis were included in the study. Q-switched Nd:YAG laser treatment was applied for a total of three sessions every two weeks. The patients were re-evaluated one month after the last session.

**Results:** The most common type of onychomycosis was the distal lateral (73.1%) type. The average of the onychomycosis score index values, which were measured to evaluate the clinical response, decreased significantly after the treatment (p=0.001).

**Conclusion:** Q-Switched Nd:YAG (1064 nm) laser is a safe method in onychomycosis patients. It can be recommended especially in patients who do not want to use oral antifungals or have contraindications. Longer sessions may be required for effectiveness.

Keywords: Q-switched Nd:YAG laser, Onychomycosis, Nail

### Introduction

Onychomycosis is a fungal infection of the nail caused by dermatophytes, non-dermatophytic molds or candida species. Although it is seen in 10% of the population in general, it is observed in more than 50% of those over the age of 70 [1]. Clinical findings, microscopic examination and mycological culture are used in diagnosis. When onychomycosis is not treated, a non-cosmetic appearance, pain and secondary bacterial infections of the nails may occur. In treatment, chemical debridement, topical antifungals and systemic antifungals are used alone or in combination [2]. In recent years, laser therapy has become an alternative treatment for onychomycosis. Most laser systems use heat effects or work with the breakdown of fungal structures and the production of toxic reactive

oxygen species, thereby disrupting the mitochondrial membrane potential [3].

In the literature, there are onychomycosis treatment results with various laser types [4,5,6]. Carbon dioxide  $(CO_2)$  laser, kills fungi by directly disrupting the tissues [7]. On the other hand, the  $CO_2$  laser is no longer used due to its pain and trauma side effects. In a study, it was shown that a long-pulse neodymium-doped yttrium aluminum garnet (Nd:YAG) laser with a wavelength of 1064 nm could cure 52% of 154 infected nails in 33 onychomycosis patients [8]. Another approach is the idea that fungal hyphae can be destroyed with extremely short pulses of a Q-switched laser [9].

However, studies with more case series are needed to select the standard treatment plan and the best dose regimen. Our aim in



Address for Correspondence: Assoc. Prof., Nihal Altunışık, Inonu University Faculty of Medicine, Department of Dermatology, Malatya, Turkey Phone: +90 536 238 57 99 E-mail: ngold2001@yahoo.com ORCID ID: orcid.org/0000-0001-6844-1097 Received: 06.05.2023 Accepted: 01.06.2023

😳 🛈 🔆 🖨 Licensed under a Creative Commons Attribution-NonCommercial-NoDerivatives 4.0 (CC BY-NC-ND) International License.

our study is to evaluate the results of Q-switched Nd:YAG laser in the treatment of onychomycosis and compare them with the data in the literature.

### **Materials and Method**

Twenty-six patients diagnosed with onychomycosis after clinical and microscopic examination were included in the study. Demographic characteristics, nail fungus type, treatment history and onychomycosis score index (OSI) values of the cases were recorded. Informed consent form consent was obtained from the patients. Pregnant women, cases with subungual hematoma or nevoid formation in the nail, and participants with diseases affecting the nail plate (such as lichen planus or atopic dermatitis) were not included in the study. Clinical and mycological evaluations were performed before the treatment and one month after the last session of the laser treatment (Figure 1).

### **Determining Onychomycosis Severity**

The nail area held (1-10=1, 11-25%=2%, 26-50=3, 51-75%=4%, 76-100=5), the proximity of the disease to the matrix (matrix involvement=5), whether it is >2 mm dermatophytoma or subungual hyperkeratosis (absent=0, present=10) are evaluated and the obtained scores are collected [10].

### **Laser Therapy**

Q-switched 1064 nm Nd:YAG Laser (Lutronic, Spectra) was applied to the patients for three sessions with an interval of two weeks. The parameters used were determined as, 8 J/cm<sup>2</sup>, spot size 4 mm and frequency 5-Hz. Laser scanning was performed on the nail plate, proximal and lateral nail folds and hyponychium. No anesthetic was applied before the laser. The endpoint during laser application was that the patient felt pain. No side effects were observed during or after laser application in the patients. Patients who completed three sessions of treatment were re-evaluated one month after the last session. Patients were instructed not to use any other antifungal therapy during this treatment. No side effects were detected in the patients who were called for control one month after the treatment.

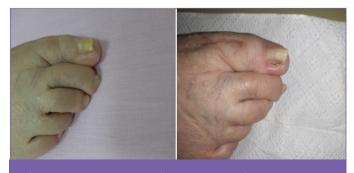

Figure 1. Pre-treatment and post-treatment images

Before starting the study, approval was obtained from the Malatya Clinical Research Ethics Committee (decision no: 2019/13, date: 06.02.2019).

### **Statistical Analysis**

All data were expressed as mean  $\pm$  standard deviation and statistically analyzed with SPSS 19.0 (SPSS Inc. USA). The clinical profile of the patients was analyzed with the chi-square test for qualitative variables. Student's t-test was used to compare quantitative variables. A probability level of 5% was considered statistically significant (p<0.05).

### **Results**

Demographic and clinical data are shown in Table 1. A total of 26 patients were included in the study. The mean age of the patients was  $50.6\pm12$  years. Sixteen (61.5%) of the patients were female and 10 (38.5%) were male. Three patients had hand involvement, one patient had both hands and feet, and all the remaining patients had foot involvement. The most common type of onychomycosis was distal lateral (73.1%), and the second most common type was total dystrophic (26.9%).

After treatment, culture growth was detected in all patients except three patients. The most abundant fungal type in culture was dermatophytes. All of the dermatophytes were trichophyton species. Candida grew in pretreatment culture in only one patient.

All of the patients were in the moderate and severe groups according to the OSI scoring. While 24 patients were evaluated as moderate according to the OSI scoring, two patients were in the severe group. After treatment, the OSI values of two patients decreased from severe to moderate. After treatment, nine patients continued to be in the severe group according to the OSI assessment, but their scores decreased. A statistically significant decrease was found in the mean of OSI values measured before and after treatment (p=0.001) (Table 2).

### Table 1. Demographic and clinical data

		Number (n)	%
	Female	16	61.5
	Male	10	38.5
Onychomycosis	Distal lateral	19	73.1
type	Total dystrophic	7	26.9

Table 2. Onychomycosis severity index scores				
	Mean ± SD	Median (min-max)	p-value	
Before treatment	25.7±7.0	26 (9-35)	0.001	
After treatment	22.2±6.9	22 (9-35)	0.001	
min-max: Minimum-maximum, SD: Standard deviation				

### Discussion

Onychomycosis is a difficult disease to treat. Because the infection is embedded in the nail. Topical antifungal agents hardly penetrate the nail plate and do not provide local therapeutic effect. Systemic oral antifungal agents are not suitable for some patients with abnormal liver function [2,11,12]. Laser therapy appears to be a promising new treatment regimen with its low side-effect profile and easy applicability.

The incidence of onychomycosis increases with age and is most common in the age range of 40-60 years [13]. The age of the patients included in our study was  $50.6\pm12$  years, consistent with the literature. The majority of the patients were women (61.5%). In our study, dermatophytes were detected most frequently in fungal culture. Elmorsy et al. [14], in their study comparing the efficacy of Q-switched Nd:YAG laser and long pulse Nd:YAG laser in the treatment of onychomycosis, found candida as the most common agent.

Although a significant decrease was detected in OSI scores after laser treatment in our study, culture positivity was detected in all patients, except three, as a result of the culture performed one month after the treatment. It was thought that this may be related to the early detection of the culture and the low specificity of the fungus culture [15]. The low negative rates in fungal culture in the early period may be due to the fact that laser energy does not kill all fungal colonies in the infected nail and limits their ability to proliferate and survive [16]. In their study, Elmorsy et al. [14] reported that in 10 onychomycosis patients who applied five sessions of laser treatment with 1064 nm Q-switched Nd:YAG laser once a month, they found the rate of mycological clearance as 30% immediately after the last laser session and 50% at the 6-month follow-up [n]. Kim et al. [17] found clinical improvement with Nd:YAG laser treatment in onychomycosis patients as 47.6% and 57.1% at 12 and 24 weeks, respectively. In a study comparing the number of 1064 nm Nd-YAG laser applications to onychomycosis patients, the efficacy was found to be higher in the group with more applications and in patients with milder disease severity [18].

In the literature, it has been reported that the mycological and clinical efficacy of combining topical drugs with laser therapy is significantly higher than laser therapy alone [19]. In a clinical study in which the efficacy of Q-Switched Nd:YAG (1064 nm) laser in the treatment of onychomycosis was compared with oral itraconazole, one group of patients received weekly laser treatment and the other group received itracanazole treatment for 3 months. It was found that Q-switched Nd:YAG laser (1064 nm) application in onychomycosis patients was more effective than itraconazole in 3-month treatment, and both methods were effective in one-year follow-up [20].

The exact mechanism of laser therapy in onychomycosis is still under investigation. Various laser and light sources used in the treatment of onychomycosis have the potential to destroy dermatophytes by various methods, including photothermal and photochemical effects. Q-switched Nd-YAG lasers exert both selective photothermal and photomechanical effects on the fungus. It is thought that denaturing one or more molecules in the pathogen in this way can inactivate the fungi [21]. Another possible mechanism is to stimulate the immune system response to attack the organism. All of these hypotheses describe how the host cells surrounding the infected tissue are protected from this attack with little or no damage [22].

In our study, the patients did not have any complaints other than mild pain during the procedure, and no side effects were observed during and after the procedure. Similar side effects have been reported in the literature, most commonly mild, tolerable pain. In a study comparing the effectiveness of long-pulsed Nd:YAG (1064 nm) laser and Q-Switched Nd:YAG (1064 nm) laser in onychomycosis, it was found that Q-Switched Nd:YAG laser has fewer side effects than long pulse Nd:YAG laser in terms of pain intensity during the procedure [14].

### **Study Limitations**

The low number of participants and the short follow-up period are the limitations of our study.

### Conclusion

We believe that Q Switched Nd:YAG (1064 nm) laser is a safe treatment method in patients with onychomycosis. It can be recommended especially in patients who do not want to use oral antifungals or who have contraindications. However, we think that longer sessions and longer follow-up periods may be needed for effectiveness.

### Ethics

**Ethics Committee Approval:** Before starting the study, approval was obtained from the Malatya Clinical Research Ethics Committee (decision no: 2019/13, date: 06.02.2019).

**Informed Consent:** Informed consent form consent was obtained from the patients.

Peer-review: Externally and internally peer-reviewed.

### **Authorship Contributions**

Surgical and Medical Practices: N.A., İ.D., K.N.Ö., S.Ş., Concept: N.A., D.T., İ.D., Design: N.A., S.Ş., Data Collection or Processing: N.A., İ.D., Analysis or Interpretation: D.T., Literature Search: N.A., D.T., İ.D., K.N.Ö., Writing: N.A., İ.D. **Conflict of Interest:** No conflict of interest was declared by the authors.

**Financial Disclosure:** Inonu University Scientific Research Project Coordination Unit (project code: TSG-2019-1657).

### References

- Köse ÖK, Güleç AT. Diagnosis and treatment of onychomycosis. Turkiye Klinikleri J Dermatol-Special Topics 2016;9:13-19.
- Ameen M, Lear JT, Madan V, Mohd Mustapa MF, Richardson M. British Association of Dermatologists' guidelines for the management of onychomycosis 2014. Br J Dermatol 2014;171:937-958.
- Paasch U, Mock A, Grunewald S, Bodendorf MO, Kendler M, Seitz AT, Simon JC, Nenoff P. Antifungal efficacy of lasers against dermatophytes and yeasts in vitro. Int J Hyperthermia 2013;29:544-550.
- Kalokasidis K, Onder M, Trakatelli MG, Richert B, Fritz K. The Effect of Q-Switched Nd:YAG 1064 nm/532 nm Laser in the Treatment of Onychomycosis In Vivo. Dermatol Res Pract 2013;2013:379725.
- 5. Ortiz AE, Avram MM, Wanner MA. A review of lasers and light for the treatment of onychomycosis. Lasers Surg Med 2014;46:117-124.
- Becker C, Bershow A. Lasers and photodynamic therapy in the treatment of onychomycosis: a review of the literature. Dermatol Online J 2013;19:19611.
- Borovoy M, Tracy M. Noninvasive CO 2 laser fenestration improves treatment of onychomycosis. Clin Laser Mon 1992;10:123-124.
- Zhang RN, Wang DK, Zhuo FL, Duan XH, Zhang XY, Zhao JY. Long-pulse Nd:YAG 1064-nm laser treatment for onychomycosis. Chin Med J (Engl) 2012;125:3288-3291.
- Vural E, Winfield HL, Shingleton AW, Horn TD, Shafirstein G. The effects of laser irradiation on Trichophyton rubrum growth. Lasers Med Sci 2008;23:349-353.
- 10. Carney C, Tosti A, Daniel R, Scher R, Rich P, DeCoster J, Elewski B. A new classification system for grading the severity of onychomycosis: Onychomycosis Severity Index. Arch Dermatol 2011;147:1277-1282.

- Eisman S, Sinclair R. Fungal nail infection: diagnosis and management. BMJ 2014;348:g1800.
- Westerberg DP, Voyack MJ. Onychomycosis: Current trends in diagnosis and treatment. Am Fam Physician 2013;88:762-770.
- Ständer H, Ständer M, Nolting S. Häufigkeit des Pilzbefalles bei Nagelpsoriasis [Incidence of fungal involvement in nail psoriasis]. Hautarzt 2001;52:418-422.
- 14. Elmorsy EH, Abou Khadr NA, Taha AAA, Abdel Aziz DM. Long-Pulsed Nd:YAG (1,064 nm) Laser Versus Q-Switched Nd:YAG (1,064 nm) Laser for Treatment of Onychomycosis. Lasers Surg Med 2020;52:621-626.
- Meireles TE, Rocha MF, Brilhante RS, Cordeiro Rde A, Sidrim JJ. Successive mycological nail tests for onychomycosis: a strategy to improve diagnosis efficiency. Braz J Infect Dis 2008;12:333-337.
- Kozarev J, Vizintin Z. Novel laser therapy in treatment of onychomycosis. J Laser Health Acad 2010;1:1-8.
- Kim MS, Jung JY, Cho EB, Park EJ, Kim KH, Kim KJ. The effectiveness of 1,064nm long-pulsed Nd:YAG laser in the treatment of severe onychomycosis. J Cosmet Laser Ther 2016;18:317-322.
- Zhang RN, Zhuo FL, Wang DK, Ma LZ, Zhao JY, Li LF. Different Numbers of Long-Pulse 1064-nm Nd-YAG Laser Treatments for Onychomycosis: A Pilot Study. Biomed Res Int 2020;2020:1216907.
- Zhou BR, Lu Y, Permatasari F, Huang H, Li J, Liu J, Zhang JA, Luo D, Xu Y. The efficacy of fractional carbon dioxide (CO2) laser combined with luliconazole 1% cream for the treatment of onychomycosis: A randomized, controlled trial. Medicine (Baltimore) 2016;95:e5141.
- Kandpal R, Arora S, Arora D. A Study of Q-switched Nd:YAG Laser versus Itraconazole in Management of Onychomycosis. J Cutan Aesthet Surg 2021;14:93-100.
- 21. Zawar V, Sarda A, De A. Clearance of Recalcitrant Onychomycosis Following Q-switched Nd-Yag Laser. J Cutan Aesthet Surg 2017;10:226-227.
- Kalokasidis K, Onder M, Trakatelli MG, Richert B, Fritz K. The Effect of Q-Switched Nd:YAG 1064 nm/532 nm Laser in the Treatment of Onychomycosis In Vivo. Dermatol Res Pract 2013;2013:379725.

# Retrospective Evaluation of Patients Diagnosed with Hidradenitis Suppurativa According to Hurley Stages

### 👁 Zeynep Altan Ferhatoğlu<sup>1</sup>, 👁 Özkan Sever<sup>1</sup>, 👁 Bilun Reşit<sup>1</sup>, 👁 Burhan Engin<sup>1</sup>

Istanbul University-Cerrahpasa, Cerrahpasa Faculty of Medicine, Department of Dermatology and Venereology, Istanbul, Turkey

### ABSTRACT

**Background:** Hidradenitis suppurativa (HS) is a chronic inflammatory skin disease with a prevalence ranging from less than 1% to 4% in the population. The disease affects the apocrine glands and is poorly understood. HS lesions are typically found in intertriginous areas. Genetic and environmental factors, such as high body mass index (BMI) and smoking, are believed to contribute to lesion development. The lesions are classified into three Hurley stages, and treatment varies according to the stage of the disease.

**Materials and Methods:** This study aimed to evaluate the factors that contribute to the development of HS and the treatments administered based on the Hurley stages. The purpose was to assess the factors associated with an increased risk of HS and examine the treatment approaches specific to each Hurley stage. Between the years 2018 and 2022, a retrospective evaluation was conducted on a total of 31 patients who were followed in our HS outpatient clinic at the Department of Dermatology and Venereology, Istanbul University-Cerrahpasa, Cerrahpasa Faculty of Medicine. The evaluation focused on gender distribution, smoking rates, BMI, and the treatments received, categorized according to the Hurley stages.

**Results:** When we retrospectively examined the data of 31 patients, 21 were male, and 10 were female. The mean age of male patients was 36, while the mean age of female patients was 30.9. Among the patients, 19% were classified as Hurley stage 1, 29% as Hurley stage 2, and 51% as Hurley stage 3. The smoking rates were 50% in Hurley stage 1, 55% in Hurley stage 2, and 62% in Hurley stage 3. When comparing BMI, the mean BMI was 26.16 kg/m<sup>2</sup> in Hurley stage 1, 27.66 kg/m<sup>2</sup> in Hurley stage 2, and 31.25 kg/m<sup>2</sup> in Hurley stage 3. In terms of treatment, 66% of Hurley stage 1 patients received systemic antibiotic treatment, while all patients in Hurley stage 2 and 3 received systemic antibiotic therapy. None of the Hurley stage 1 patients used adalimumab, while the rate of adalimumab use was 33% in Hurley stage 2 and 42% in Hurley stage 3.

**Conclusion:** When examining the patients who presented to our clinic, it was observed that HS disease is more prevalent among men, smokers, and individuals with a higher BMI. However, further studies with larger patient cohorts are still necessary to validate these findings.

Keywords: Hidradenitis suppurativa, Hurley stage, Smoking, Body mass index

### Introduction

Hidradenitis suppurativa (HS) is a chronic and recurrent inflammatory skin disease with a prevalence ranging from less than 1% to 4% in the population [1,2]. Numerous studies have reported a higher prevalence of HS in women compared to men [3,4,5]. It is predominantly observed in individuals in their second and

third decades of life [3,4,5]. HS affects the apocrine glands, and its etiology is believed to involve follicular occlusion, although it remains poorly understood [6]. The disease commonly manifests in intertriginous areas such as the axilla, inguinal, inframammary, perianal, and perineal regions, and less frequently in the scrotum, vulva, pubic area, and abdomen [7]. Lesions associated with HS may



Address for Correspondence: Zeynep Altan Ferhatoğlu MD, Istanbul University-Cerrahpasa, Cerrahpasa Faculty of Medicine, Department of Dermatology and Venereology, Istanbul, Turkey Phone: +90 534 878 77 48 E-mail: zeynepaltanferhatoglu@gmail.com ORCID ID: orcid.org/0000-0003-3090-656X

Phone: +90 534 878 77 48 E-mail: zeynepaltanferhatoglu@gmail.com ORCID ID: orcid.org/0000-0003-3090-656X Received: 18.05.2023 Accepted: 01.06.2023

😥 🔆 🔄 Licensed under a Creative Commons Attribution-NonCommercial-NoDerivatives 4.0 (CC BY-NC-ND) International License.

cause pain, discharge, and malodor, which can have significant psychosocial impacts on patients [8]. Typical HS lesions include nodules, abscesses, fistulas, skin tunnels, comedones, and scars [8,9]. HS lesions are classified into three Hurley stages [10,11]. Hurley stage 1 is characterized by the development of abscesses without scar or tunnel formation, while Hurley stage 2 involves abscesses frequently accompanied by tunnels and scars. Hurley stage 3 is characterized by diffuse involvement [10,11]. Genetic factors, as well as physical factors such as friction and pressure, are believed to contribute to lesion development [12,13,14,15]. Research has shown that HS is more prevalent in individuals with a high body mass index (BMI) and in smokers [16,17]. The management and treatment of HS patients vary according to the Hurley stage.

### **Materials and Methods**

This retrospective study included patients who were diagnosed with HS and presented to the HS follow-up Clinic at the Department of Dermatology and Venereology, Istanbul University-Cerrahpasa, Cerrahpasa Faculty of Medicine between January 1, 2018, and June 15, 2022.

### **Statistical Analysis**

The registered data of the patients in the HS clinic were retrospectively analyzed. Patient characteristics such as age, gender, Hurley stages, smoking status corresponding to these stages, treatments received, and BMI were assessed retrospectively.

The approval of Istanbul Univeristy-Cerrahpasa, Cerrahpasa Faculty of Medicine Ethics Committee was taken before initiating the study (number: E-83045809-604.01.01-649573, date: 21.03.2023).

### Results

In this study, 31 patients diagnosed with HS whose data were accessible followed at HS clinic between 2018 and 2022 were included. Of the total 31 patients included in the study, 21 were male (67.74%) and 10 were female (32.25%). The mean age of male patients included in the study was 36, while the mean age of female patients was 30.9. At the time of diagnosis, 19.35% of all patients included in the study were Hurley stage 1, 29.03% were Hurley stage 2, and 51.61% were Hurley stage 3. The patients we followed in our HS outpatient clinic were predominantly hurley stage 3. Of the Hurley stage 1 patients, 50% had a history of smoking, while 55.55% of Hurley stage 2 patients and 62.5% of Hurley stage 3 patients had a smoking history. The mean BMI was 26.16 kg/m<sup>2</sup> for Hurley stage 1 patients, 27.66 kg/m<sup>2</sup> for Hurley stage 2 patients, and 31.25 kg/ m<sup>2</sup> for hurley stage 3 patients. The smoking rates and BMI of the patients included in the study according to hurley stages are shown in Table 1. While 66% of Hurley stage 1 patients had a history of using systemic antibiotics, all Hurley stage 2 and 3 patients had a history of systemic antibiotic use. None of the Hurley stage 1 patients had a history of using adalimumab, whereas the rate of adalimumab use was 33.33% in Hurley stage 2 and 43.75% in Hurley stage 3. The treatments received by the patients are shown in Table 2.

### Discussion

According to research and studies, factors contributing to the pathogenesis of HS and the reasons for its increased incidence have been identified. A study conducted in the United Kingdom, which included undiagnosed patients, reported an incidence rate of 0.77 [18]. Studies conducted in North America and Europe have shown that HS is more common in women [19,20,21]. In a study conducted in France, it was found that the incidence of HS disease in women was approximately 3.6 times higher than in men [22]. However, in our clinic, we observed a higher incidence in men than in women among the patients who sought medical care. Similarly, another study conducted in Korea found a higher incidence rate of HS in men [23]. The difference in HS incidence rates between genders among European and Asian countries is associated with smoking habits [24]. In our study, the number of male smokers was higher than that of female smokers (55.5% male, 44.5% female).

Studies have observed a positive correlation between smoking and the development of HS. Patients with HS were found to smoke or have a smoking history at the time of diagnosis [25]. A retrospective study conducted in the United States found a higher incidence rate of HS in smokers compared to non-smokers [26]. Nicotine and other tobacco components have been identified as potential contributing factors to follicular occlusion, neutrophil chemotaxis, TNF-alpha production by keratinocytes, and stimulatory effects on Th17 cells [27,28]. In our study, the number of smokers and non-smokers was equal in Hurley stages 1, but the ratio of smokers to non-smokers was higher in Hurley stages 2 and 3. Furthermore, some studies have shown that a smoking history increases disease severity [29,30]. A multicenter study conducted in Turkey and published in 2021 revealed that the incidence rate in men is higher than in women and that it leads to more severe disease in smokers [31]. In

Table 1. Smoking rates and body mass index of the patients			
Hurley stage	Smokers	Body mass index	
1	50%	26.16 kg/m <sup>2</sup>	
2	55.55%	27.66 kg/m <sup>2</sup>	
3	62.5%	31.25 kg/m <sup>2</sup>	

Table 2. Treatments administered			
Hurley stage	Systemic antibiotic	Adalimumab	
1	66%	-	
2	100%	33.33%	
3	100%	43.75%	

our study, the highest proportion of heavy smokers was observed in Hurley stage 3, and we observed that smoking increases disease severity.

The relationship between HS and BMI has been investigated in numerous studies. Although the results are conflicting, many studies have found a positive correlation between HS and BMI [32]. Our study also yielded similar results. The average BMI of Hurley stage 1 patients was 26.16 kg/m<sup>2</sup>, stage 2 patients had 27.66 kg/m<sup>2</sup>, and stage 3 patients had 31.25 kg/m<sup>2</sup>. BMI was found to be above the normal range in all stages, and the average BMI increased with higher stages. Our study also supports the positive correlation between HS and BMI. However, it is important to note that both factors are influenced by many other factors, and the causes of HS are still not fully understood.

When the data of the patients followed in our hospital's HS clinic were examined according to Hurley stages and the treatments administered, it was observed that 66% of Hurley stage 1 patients received systemic antibiotic treatment, while all patients in Hurley stages 2 and 3 were treated with systemic antibiotics. In a study of 154 patients who did not respond to oral antibiotic therapy, the efficacy of adalimumab treatment was evaluated. The study included patients with moderate and severe HS. The results showed that patients with high BMI had more severe HS symptoms, and adalimumab treatment resulted in better outcomes for these patients [33].

More studies with larger sample sizes are needed to obtain clearer data on HS.

### Study Limitations

The main limitation of our study is being a retrospective study that was conducted from a single center with a limited patient number.

### Conclusion

It is important to conduct a thorough physical examination and gather a detailed medical history when patients with a diagnosis of HS seek care at the outpatient clinic. HS is a disease that has a higher prevalence in individuals who are obese and smoke. Our study yielded similar results, however, further research with a larger sample size is necessary to enhance our understanding of the epidemiological characteristics of patients and to establish appropriate treatment strategies.

### Ethics

**Ethics Committee Approval:** The approval of Istanbul University-Cerrahpasa, Cerrahpasa Faculty of Medicine Ethics Committee was taken before initiating the study (number: E-83045809-604.01.01-649573, date: 21.03.2023).

Informed Consent: Retrospective study.

Peer-review: Externally and internally peer-reviewed.

### Authorship Contributions

Concept: Z.A.F., B.E., Design: B.E., Data Collection or Processing: Ö.S., B.R., Analysis or Interpretation: Z.A.F., B.E., Literature Search: Z.A.F., Ö.S., Writing: Ö.S., B.R.

**Conflict of Interest:** No conflict of interest was declared by the authors.

**Financial Disclosure:** The authors declared that this study received no financial support.

### References

- 1. Ingram JR. The epidemiology of hidradenitis suppurativa. Br J Dermatol 2020;183:990-998.
- Prens LM, Bouwman K, Troelstra LD, Prens EP, Alizadeh BZ, Horváth B. New insights in hidradenitis suppurativa from a population-based Dutch cohort: prevalence, smoking behaviour, socioeconomic status and comorbidities. Br J Dermatol 2022;186:814-822.
- 3. Garg A, Lavian J, Lin G, Strunk A, Alloo A. Incidence of hidradenitis suppurativa in the United States: A sex- and age-adjusted population analysis. J Am Acad Dermatol 2017;77:118-122.
- Canoui-Poitrine F, Le Thuaut A, Revuz JE, Viallette C, Gabison G, Poli F, Pouget F, Wolkenstein P, Bastuji-Garin S. Identification of three hidradenitis suppurativa phenotypes: latent class analysis of a cross-sectional study. J Invest Dermatol 2013;133:1506-1511.
- Liy-Wong C, Kim M, Kirkorian AY, Eichenfield LF, Diaz LZ, Horev A, Tollefson M, Oranges T, Philips R, Chiu YE, Ghafari G, Arnold JD, Sprague J, Nguyen H, Wan S, Atenafu EG, Pope E, Hamilton J, Naik HB, Lara-Corrales I. Hidradenitis Suppurativa in the Pediatric Population: An International, Multicenter, Retrospective, Cross-sectional Study of 481 Pediatric Patients. JAMA Dermatol 2021;157:385-391.
- von Laffert M, Stadie V, Wohlrab J, Marsch WC. Hidradenitis suppurativa/acne inversa: bilocated epithelial hyperplasia with very different sequelae. Br J Dermatol 2011;164:367-371.
- Slade DE, Powell BW, Mortimer PS. Hidradenitis suppurativa: pathogenesis and management. Br J Plast Surg 2003;56:451-461.
- Kouris A, Platsidaki E, Christodoulou C, Efstathiou V, Dessinioti C, Tzanetakou V, Korkoliakou P, Zisimou C, Antoniou C, Kontochristopoulos G. Quality of Life and Psychosocial Implications in Patients with Hidradenitis Suppurativa. Dermatology 2016;232:687-691.
- 9. Poli F, Jemec GB, Revuz J. Clinical presentation. In: Hidradenitis Suppurativa, Jemec GB, Revuz J, Leyden JJ (Eds). Springer; 2006. p. 11.
- Alikhan A, Sayed C, Alavi A, Alhusayen R, Brassard A, Burkhart C, Crowell K, Eisen DB, Gottlieb AB, Hamzavi I, Hazen PG, Jaleel T, Kimball AB, Kirby J, Lowes MA, Micheletti R, Miller A, Naik HB, Orgill D, Poulin Y. North American clinical management guidelines for hidradenitis suppurativa: A publication from the United States and Canadian Hidradenitis Suppurativa Foundations: Part I: Diagnosis, evaluation, and the use of complementary and procedural management. J Am Acad Dermatol 2019;81:76-90.
- Roenigk RK, Roenigk HH, Jr. Axillary hyperhidrosis, apocrine bromhidrosis, hidradenitis suppurativa, and familial benign pemphigus: surgical approach. In: Hurley HJ: eds. Dermatologic Surgery: principles and practice. New York: Marcel Dekker; 1989. p.729.
- van Straalen KR, Prens EP, Willemsen G, Boomsma DI, van der Zee HH. Contribution of Genetics to the Susceptibility to Hidradenitis Suppurativa in a Large, Cross-sectional Dutch Twin Cohort. JAMA Dermatol 2020;156:1359-1362.

- Kjaersgaard Andersen R, Clemmensen SB, Larsen LA, Hjelmborg JVB, Ødum N, Jemec GBE, Christensen K. Evidence of gene-gene interaction in hidradenitis suppurativa: a nationwide registry study of Danish twins. Br J Dermatol 2022;186:78-85.
- 14. Nazary M, van der Zee HH, Prens EP, Folkerts G, Boer J. Pathogenesis and pharmacotherapy of Hidradenitis suppurativa. Eur J Pharmacol 2011;672:1-8.
- 15. Alikhan A, Lynch PJ, Eisen DB. Hidradenitis suppurativa: a comprehensive review. J Am Acad Dermatol 2009;60:539-561.
- Sartorius K, Emtestam L, Jemec GB, Lapins J. Objective scoring of hidradenitis suppurativa reflecting the role of tobacco smoking and obesity. Br J Dermatol 2009;161:831-839.
- Bettoli V, Naldi L, Cazzaniga S, Zauli S, Atzori L, Borghi A, Capezzera R, Caproni M, Cardinali C, De Vita V, Donini M, Fabbrocini G, Gimma A, Pasquinucci S, Patrizi A, Pinna AL, Raone B, Ricci M, Virgili A, Balestri R. Overweight, diabetes and disease duration influence clinical severity in hidradenitis suppurativaacne inversa: evidence from the national Italian registry. Br J Dermatol 2016;174:195-197.
- Ingram JR, Jenkins-Jones S, Knipe DW, Morgan CLI, Cannings-John R, Piguet V. Population-based Clinical Practice Research Datalink study using algorithm modelling to identify the true burden of hidradenitis suppurativa. Br J Dermatol 2018;178:917-924.
- 19. Garg A, Lavian J, Lin G, Strunk A, Alloo A. Incidence of hidradenitis suppurativa in the United States: A sex- and age-adjusted population analysis. J Am Acad Dermatol 2017;77:118-122.
- Canoui-Poitrine F, Le Thuaut A, Revuz JE, Viallette C, Gabison G, Poli F, Pouget F, Wolkenstein P, Bastuji-Garin S. Identification of three hidradenitis suppurativa phenotypes: latent class analysis of a cross-sectional study. J Invest Dermatol 2013;133:1506-1511.
- Liy-Wong C, Kim M, Kirkorian AY, Eichenfield LF, Diaz LZ, Horev A, Tollefson M, Oranges T, Philips R, Chiu YE, Ghafari G, Arnold JD, Sprague J, Nguyen H, Wan S, Atenafu EG, Pope E, Hamilton J, Naik HB, Lara-Corrales I. Hidradenitis Suppurativa in the Pediatric Population: An International, Multicenter, Retrospective, Cross-sectional Study of 481 Pediatric Patients. JAMA Dermatol 2021;157:385-391.
- Canoui-Poitrine F, Le Thuaut A, Revuz JE, Viallette C, Gabison G, Poli F, Pouget F, Wolkenstein P, Bastuji-Garin S. Identification of three hidradenitis suppurativa phenotypes: latent class analysis of a cross-sectional study. J Invest Dermatol 2013;133:1506-1511.
- Lee JH, Kwon HS, Jung HM, Kim GM, Bae JM. Prevalence and comorbidities associated with hidradenitis suppurativa in Korea: a nationwide populationbased study. J Eur Acad Dermatol Venereol 2018;32:1784-1790.

- 24. Happle R. Korean gender differences in hidradenitis suppuratva: nature or nurture? J Eur Acad Dermatol Venereol 2019;33:e256.
- Revuz JE, Canoui-Poitrine F, Wolkenstein P, Viallette C, Gabison G, Pouget F, Poli F, Faye O, Roujeau JC, Bonnelye G, Grob JJ, Bastuji-Garin S. Prevalence and factors associated with hidradenitis suppurativa: results from two casecontrol studies. J Am Acad Dermatol 2008;59:596-601.
- Garg A, Papagermanos V, Midura M, Strunk A. Incidence of hidradenitis suppurativa among tobacco smokers: a population-based retrospective analysis in the U.S.A. Br J Dermatol 2018;178:709-714.
- van der Zee HH, Laman JD, Boer J, Prens EP. Hidradenitis suppurativa: viewpoint on clinical phenotyping, pathogenesis and novel treatments. Exp Dermatol 2012;21:735-739.
- Mortaz E, Adcock IM, Ito K, Kraneveld AD, Nijkamp FP, Folkerts G. Cigarette smoke induces CXCL8 production by human neutrophils via activation of TLR9 receptor. Eur Respir J 2010;36:1143-1154.
- Sartorius K, Emtestam L, Jemec GB, Lapins J. Objective scoring of hidradenitis suppurativa reflecting the role of tobacco smoking and obesity. Br J Dermatol 2009;161:831-839.
- Vazquez BG, Alikhan A, Weaver AL, Wetter DA, Davis MD. Incidence of hidradenitis suppurativa and associated factors: a population-based study of Olmsted County, Minnesota. J Invest Dermatol 2013;133:97-103.
- 31. Özkur E, Karadağ AS, Üstüner P, Aksoy B, Eşme P, Çalışkan E, Akoğlu G, Kalkan G, Demirseren DD, Polat M, Ozden MG, Kılınç F, Yalçınkaya İyidal A, Kıvanç Altunay İ, Türkmen M, Uğurer E, Baysak S, Fettahlıoğlu Karaman B, Mammadlı K, Baykal Selçuk L, Türkoğlu Z, Atcı T, Didar Balcı D, Adışen E, Temel B, Aktan Ş, Kaçar N, Gündüz K, Türel Ermertcan A, Özdemir M, Ünal Çakıter A, Çölgeçen E, Uçmak D, Kelekçi H, Ataseven A, Durmaz K, Kaya Özden H, Engin B, Yazıcı S, Alpsoy E. Clinical and demographic features of hidradenitis suppurativa: a multicentre study of 1221 patients with an analysis of risk factors associated with disease severity. Clin Exp Dermatol 2021;46:532-540.
- 32. van Straalen KR, Vanlaerhoven AMJD, Ardon CB, van der Zee HH. Body mass index at the onset of hidradenitis suppurativa. J Dtsch Dermatol Ges 2021;19:437-439.
- 33. Kimball AB, Kerdel F, Adams D, Mrowietz U, Gelfand JM, Gniadecki R, Prens EP, Schlessinger J, Zouboulis CC, van der Zee HH, Rosenfeld M, Mulani P, Gu Y, Paulson S, Okun M, Jemec GB. Adalimumab for the treatment of moderate to severe Hidradenitis suppurativa: a parallel randomized trial. Ann Intern Med 2012;157:846-855.

# Telangiectasia Macularis Eruptiva Perstans: a Case Report and Review Literature

### Nyoman Suryawati<sup>1</sup>, Herman Saputra<sup>2</sup>

<sup>1</sup>Udayana University Faculty of Medicine, Prof. dr. I.G.N.G. Ngoerah General Hospital Denpasar, Department of Dermatology and Venereology, Bali, Indonesia

<sup>2</sup>Udayana University Faculty of Medicine, Prof. dr. I.G.N.G. Ngoerah General Hospital Denpasar, Department of Pathology Anatomy, Bali, Indonesia

### ABSTRACT

Telangiectasia macularis eruptiva perstans (TMEP) is a rare variant of cutaneous mastocytosis with adults predominantly. It is characterized by erythematous or yellow-brown macules with telangiectasias on the trunk and upper limbs. Diagnosis is based on the appearance of skin lesions and histopathological findings. Dermoscopy is a useful diagnostic tool, as it can show a characteristic reticular pattern. We will report a TMEP case, focusing on clinical findings, dermoscopy, histopathology, and immunohistochemistry examination.

Keywords: Telangiectasia macularis eruptiva perstans, Dermoscopy, Histopathology, Immunohistochemistry

### Introduction

Mastocytosis is a group of diseases characterized by abnormal proliferation and accumulation of mast cells within various organs [1]. These cells release histamine and other inflammatory mediators, which can result in pruritus, flushing, nausea, vomiting, abdominal pain, diarrhea, vascular instability, and headache [1,2]. Mastocytosis can be classified as either cutaneous mastocytosis (CM) or systemic mastocytosis, the latter of which can affect the bone marrow, liver, spleen, lymph nodes, and digestive tract [1,2,3,4].

CM is characterized by the proliferation and accumulation of mast cells in the skin [5,6,7,8]. There are three main types: maculopapular cutaneous mastocytosis (MPCM), diffuse CM, and solitary mastocytoma [1,7]. Maculopapular CM is further divided into papular/plaque variants, urticaria pigmentosa (UP), and telangiectasia macularis eruptiva perstans (TMEP) [4]. The diagnosis of CM is confirmed by dermal infiltration of mast cells, visualized with hematoxylin and eosin staining, or by using special stains such as Giemsa, Toluidin blue, or Astra blue [1,3,4].

TMEP is a rare variant of skin mastocytosis, occurring in <1% of patients. It most commonly occurs in adults, although some cases have been reported in children [6,9]. Diagnosis of TMEP is based on clinical findings and histological examination, with the final diagnosis by immunohistochemistry with tryptase and c-kit [7]. Recently, dermoscopy was reported as diagnostic equipment [3] because it reveals a characteristic reticular pattern [4,7,9]. Here, we describe a case of TMEP focusing on clinical, dermoscopic, histopathological, and immunohistochemical findings.

### **Case Report**

A 51-year-old man has been experiencing an erythematous skin rash on his chest, back, and upper limbs for 11 years. The lesions typically improve within a few months, but leave hyperchromic lesions. He reports no itchiness associated with the rash. He denies experiencing fever, chest pain, abdominal pain, weight loss, diarrhea, syncope, bone pain, joint pain, or oral ulcers. He has been treated with antiallergic and antihistamine tablets, as well as corticosteroid cream,



Address for Correspondence: Nyoman Suryawati MD, Udayana University Faculty of Medicine, Department of Dermatology and Venereology, Prof. dr. I.G.N.G. Ngoerah General Hospital Denpasar, Bali, Indonesia

Phone: +62 817447279 E-mail: suryawati@unud.ac.id ORCID ID: orcid.org/0000-0002-5959-3934 Received: 09.01.2023 Accepted: 01.03.2023

😳 🛈 🔆 🖨 Licensed under a Creative Commons Attribution-NonCommercial-NoDerivatives 4.0 (CC BY-NC-ND) International License.

with no improvement. He has no personal history of allergies, nor are there any allergies reported in his family. He has a history of hypertension and has been on amlodipine for the past three years. The physical examination revealed no abnormalities.

Dermatological status on the chest, back, and upper limbs showed erythematous-brownish macules with size 0.5 to 3 cm, confluent residual hyperchromic macules, and telangiectasis (Figures 1, 2, 3). Darier's sign is negative, and dermoscopy reveals mild erythema, thin tortuous linear vessels, and a delicate pigment network on a yellow-brown background (Figure 4). There was no abnormality on a blood, renal, or liver function test. Histopathology revealed edema in the superficial dermis with inflammatory cells containing lymphocyte and mast cells in the blood vessel's perivascular, periadnexal, and telangiectasis (Figures 5, 6). Giemsa stain showed mast cells in perivascular and periadnexal (Figure 7), highlighted on CD117 immunohistochemical stain (Figures 8, 9).

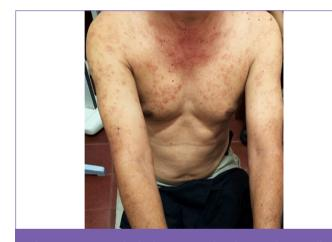

**Figure 1.** Dermatological status on the chest and upper limb showed erythematous-brownish macules

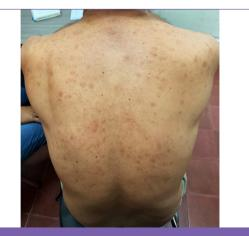

**Figure 2.** Dermatological status on the back showed erythematous-brownish macules

The patient was diagnosed with TMEP and received treatment with cetirizine 10 mg once daily and ketotifen 1 mg twice daily. Additionally, the patient was advised to avoid histamine-releasing agents such as alcohol, anticholinergic drugs, aspirin, non-steroidal anti-inflammatory drugs, heat, friction, and opioids. Although the patient showed improvement with medication, further evaluation is needed to determine the possibility of systemic involvement. Written informed consent was obtained from the patient.

### Discussion

The skin manifestation in TMEP is non-pruritic and tends to be confluent and persistent. Darier's sign is usually negative or weakly positive because of the lesion's lower density of mast cells [6,10]. The mechanism of telangiectasia and erythematous lesions in TMEP is a local release of mediators and angiogenic factors from activated mast cells, which cause permanent vasodilation [4]. The molecular pathogenesis of TMEP remains unclear; several studies have reported

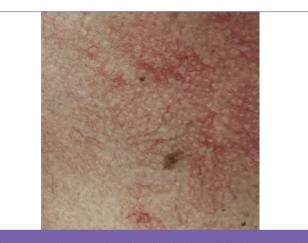

**Figure 3.** A close-up view of a skin lesion on the chest showed multiple telangiectases

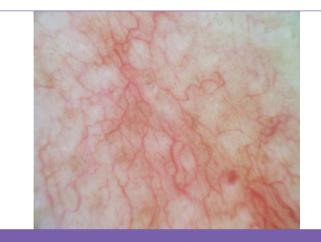

**Figure 4.** Dermoscopy reveals mild erythema, thin tortuous linear vessels, and a delicate pigment network on a yellow-brown background

point mutations in the *KIT* gene [5,10]. KIT is a type III tyrosinase kinase expressed on mast cells and melanocytes and is a major growth factor of mast cells. A cohort study of 34 TMEP patients detected that 12 patients (35.3%) show the KIT mutations at codon 816 [10].

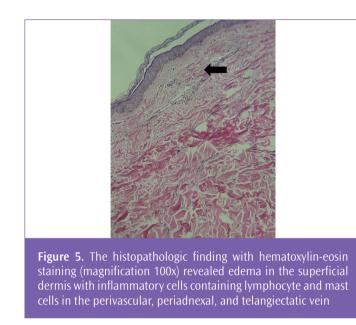

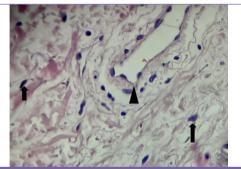

**Figure 6.** A close-up view showed the mast cell and dilatated blood vessel (magnification 400x)

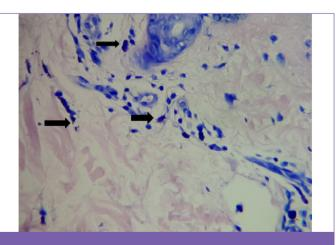

**Figure 7.** Giemsa stain showed mast cells in perivascular and periadnexal

Dermoscopy, *in vivo* epiluminescence microscopy, is a non-invasive method that provides a rapid and easy evaluation of the color and microstructure of the epidermis, dermo-epidermal junction, and papillary dermis [3,7]. This method not only aids in diagnosing CM but can also differentiate between TMEP and CM variants or other exanthematous skin diseases [3,4]. Akay et al. [4] reported dermoscopy patterns of CM with pigmented network and reticular vascular patterns [9]. The pigmented network was observed mainly in MPCM and UP cases. The reticular vascular pattern was in the TMEP case, corresponding to dilatation and vascular proliferation associated with mast cells in the dermis [4,6,7,9].

Histopathologically the mast cell infiltration of TMEP is predominantly located in the upper third of the dermis and usually clusters around dilated capillaries and superficial venule plexuses [1,4,6]. When the mast cell numbers were within the normal range, the specific stain highlighted these cells, including



**Figure 8.** Mast cell was highlighted with CD117 immunohistochemical stain (magnification 100x)

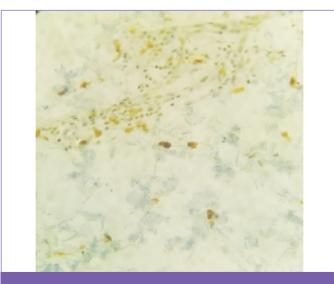

**Figure 9.** Mast cell was highlighted with CD117 immunohistochemical stain (magnification 400x)

Giemsa and immunohistochemistry with CD117 [6]. Mast cells constitutively express type III receptor tyrosine kinase *KIT* (CD117). It is encoded by c-kit proto-oncogene and is involved in mast cell development and survival. *KIT* activation changes result in mast cell accumulation, abnormal migration, and activation in various tissues. This mutation in CM indicates a condition of more aggressive mastocytosis [6].

Diagnosis of TMEP, in our case, is according to the correlation between clinical manifestation, dermoscopic examination, histopathological results, and immunohistochemistry. The clinical finding showed small, irregular reddish-brown telangiectatic macules on the predilection areas (chest, back, and upper limbs), with dermoscopy findings matching the pattern in the TMEP case. The biopsy result showed mast cell infiltration in the upper third of the dermis and around dilated capillaries, highlighted by Giemsa and immunochemistry with CD117 staining.

CM management aims to avoid and to treat symptoms caused by mast cell mediator release [6]. An essential first step is to avoid provocative events such as certain foods, sunlight, heat, cold, alcohol, drugs, or allergens [1,8]. First-line agents include systemic antihistamines [6]. Ketotifen, an antihistamine and mast-cell stabilizer, one of the best treatments for CM, was given once every evening due to its sedative effect. Bilastine, the second generation of H1-antihistamine, was given as a substitutive every morning due to its higher affinity for histamine H1 receptor than cetirizine, lack of cardiac toxicity, and sedation [6]. Second-line treatments include topical calcineurin inhibitors, oral sodium cromolyn, phototherapy, and mast cell degranulation inhibitors [1,6]. Topical glucocorticoids improve pruritus, whealing, and infiltration and can use for limited symptomatic lesions [6,8]. Phototherapy with psoralen ultraviolet A or ultraviolet B therapy can help reduce pruritus and skin symptoms [8]. Total body electron beam therapy has also been reported effective for TMEP treatment [8]. Five hundred eighty-five nm flashlamp-pulsed dye laser reduces the lesions' vascularity [6,8]. The leukotriene antagonists, such as montelukast, have been used for pediatric cases and have shown promising results [1,8].

Most cases of TMEP are confined to the skin; however, systemic involvement may occur in 35-50% of patients within six years or more after onset. The risk increases with age, so it is necessary to monitor patients regularly [5,6]. Several laboratory tests and diagnostic imaging studies can assist in the routine evaluation and establish systemic involvement. Diagnostic recommendations for baseline evaluation of adult mastocytosis patients are complete blood count, liver function tests, serum chemistry and tryptase, bone marrow biopsy, and aspirate. Abdominal ultrasound or CT scan, gastrointestinal endoscopy, bone X-ray, or scan are additional investigations for the initial evaluation of a mastocytosis patient, especially if a systemic involvement is suspected [2]. In our case, TMEP still needs further evaluation possibility of systemic involvement.

### Conclusion

In this case, the diagnosis of TMEP is according to the correlation between clinical findings, dermoscopic examination, histopathological results, and immunohistochemistry with CD117. Our case was treated with cetirizine and ketotifen, and we were also advised to avoid histamine-releasing substances. Although the patient showed improvement with medication, further evaluation is needed to assess the possibility of systemic involvement.

### Ethics

**Informed Consent:** Written informed consent was obtained from the patient.

Peer-review: Internally peer-reviewed.

### **Authorship Contributions**

Surgical and Medical Practices: N.S., Concept: N.S., H.S., Design: N.S., Data Collection or Processing: N.S., H.S., Analysis or Interpretation: N.S., H.S., Literature Search: N.S., H.S., Writing: N.S.

**Conflict of Interest:** No conflict of interest was declared by the authors.

**Financial Disclosure:** The authors declared that this study received no financial support.

### References

- Wilmas K, Wohlmuth-Wieser I, Duvic M. Telangiectasia macularis eruptiva perstans: an old terminology, still frequently used. Dermatol Online J 2017;23:13030/qt6zx243zm.
- 2. Turchin I, Barankin B, Schloss E. Unusual cutaneous findings of urticaria pigmentosa and telangiectasia macularis eruptiva perstans associated with marked myelofibrosis. Int J Dermatol 2006;45:1215-1217.
- Miller MD, Nery NS, Gripp AC, Maceira JP, Nascimento GM. Dermatoscopic findings of urticaria pigmentosa. An Bras Dermatol 2013;88:986-988.
- Akay BN, Kittler H, Sanli H, Harmankaya K, Anadolu R. Dermatoscopic findings of cutaneous mastocytosis. Dermatology 2009;218:226-230.
- Severino M, Chandesris MO, Barete S, Tournier E, Sans B, Laurent C, Apoil PA, Lamant L, Mailhol C, Laroche M, Fraitag S, Hanssens K, Dubreuil P, Hermine O, Paul C, Bulai Livideanu C. Telangiectasia macularis eruptiva perstans (TMEP): A form of cutaneous mastocytosis with potential systemic involvement. J Am Acad Dermatol 2016;74:885-91.e1.
- Bintanjoyo L, Mae M, Cruz H, Dayrit J. Telangiectasia macularis eruptiva perstans in an Indian man: Correlation between clinical, dermoscopic, histopathological, and immunohistochemical findings. J Phil Dermatol Soc 2017;88-90.
- Vano-Galvan S, Alvarez-Twose I, De las Heras E, Morgado JM, Matito A, Sánchez-Muñoz L, Plana MN, Jaén P, Orfao A, Escribano L. Dermoscopic

features of skin lesions in patients with mastocytosis. Arch Dermatol 2011;147:932-940.

- 8. Alsubait S, Deeb A, Zimmermann N, Bhaskaran J, Salkeni M. Resolution of Telangiectasia Macularis Eruptiva Perstans with Successful Treatment of Synchronous Large Granular Lymphocytic Leukemia. Ann Hematol Oncol 2015;2:1052.
- 9. Malakar S, Mukherjee SS. Telangiectasia macularis eruptive perstans under the dermoscope in the skin of color. Our Dermatology Online. 2018;9:458-459.
- 10. Jia QN, Fang K, Qu T. Unilateral telangiectasia macularis eruptiva perstans with an unusual clinical presentation. J Dermatol 2018;45:e201-e202.