

Case Report

DOI: 10.6003/jtad.1374c3

Generalized Lichen Nitidus with Oral Involvement

Derya Yayla,¹ MD, Müzeyyen Gönül,¹ MD, Seray Külcü Çakmak,¹ MD, Işılay Bilge Yılmaz,² MD

Address: ¹Dermatology Clinic and ²Pathology Clinic, Numune Education and Research Hospital, Ankara, Turkey *E-mail:* muzeyyengonul@gmail.com

* Corresponding Author: Dr. Müzeyyen Gönül, Numune Education and Research Hospital, Dermatology Clinic, Ankara, Turkey

Published:

J Turk Acad Dermatol 2013; **7 (4)**: 1374c3 This article is available from: http://www.jtad.org/2013/4/jtad1374c3.pdf **Key Words:** Lichen nitidus, lichenoid infiltration, oral involvement

Abstract

Observations: Lichen nitidus is a rare dermatosis of unknown origin, characterized by the presence of shiny, pinpoint, skin-colored papules that may be asymptomatic or slightly pruriginous. Generalized form of lichen nitidus, especially, associated with oral involvement is even rare. We report a 37 year-old woman who had generalized lichen nitidus with oral involvement.

Introduction

Lichen nitidus (LN) is an uncommon, chronic, papulosquamous, inflammatory disorder [1, 2, 3]. It is usually asymptomatic and characteristically presented with 2-5 mm sized, flesh-colored papules with a flat, shiny surface [4, 5]. Lesions are predominantly observed on the chest, abdomen, glans penis and flexor surface of the extremities [3, 6].

Lichen nitidus almost always has a localized distribution but it can be rarely generalized. Also, oral involvement of LN is very rare [**7**, **8**].

Case Report

A 37 year-old applied with a pruritic papular eruption unresponsive to topical corticosteroid for 2 months. The dermatological examination revealed multiple, shiny, 1-2 mm sized flesh-colored papules on her lumbosacral area, gluteal and abdominal regions and upper extremities. Also, multiple, grouped, 1-2 mm sized grayish-white papules were seen on her hard palate in oral mucosal examination (**Figure 1**). She had subungual hyperkeratosis on her foot nails. The native preparation with KOH was positive. She did not have history of any medication and any manifestations of other systemic disease. The routine laboratory tests were normal.

The histopathological examination of biopsy specimen showed parakeratosis, relatively thinned epidermis over the band like lymphocytic infiltrate (**Figure 2**). Rete ridges were elongated and there was typical small, circumscribed lesion occupying only a couple of dermal papilla. The diagnosis of LN was made clinically and histopathologically.

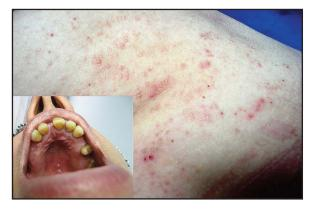

Figure 1. Multiple, shiny, 1-2 mm in diameter, fleshcolored papules. **Small figure:** Multiple, grouped, 1-2 mm in diameter, grayish-white papules are seen on the hard palate

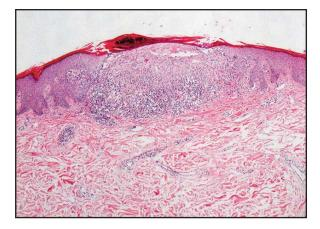

Figure 2. Band like lymphocytic infiltrate under the relatively thinned epidermis and elongated rete ridges and typical small, circumscribed lesion occupying only a couple of dermal papilla (H&E x50)

Itraconazole therapy was suggested to the patient because she had also tinea unguium. Subsequently she was lost to follow up.

Discussion

Lichen nitidus was first described by Pinkus in 1901. Some authors suggest that lichen nitidus represents a variant of lichen planus and some of them suspect it to be a type of tuberculid [3, 9, 10]. There is no obvious racial or sex predominance but most cases are children and young adults [1, 3]. The disease is usually localized and generalized presentation is very rare. The other variants of LN are confluent, vesicular, hemorrhagic, familial, palmar and plantar, spinosus follicular, perforating, linear and keratodermic LN [2, 3, 8, 11, 12]. Histopathological findings in all of these forms are similar; atypical acanthosis and parakeratosis in the epidermis, the well-circumscribed, granulomatous, lymphohistiocytic infiltrates, which are composed of epithelioid histiocytes surround by a rim of small lymphocytes and appear to be clutched by elongated rete ridges in a 'ball-and-claw' manner [1, 2].

Generalized LN, a rare form of the disease is characterized by multiple, shiny, dome-shaped papules occurring over the entire body [**11**]. In contrast with other forms of LN, generalized subtype is often associated with varying degrees of pruritus [**1**]. Our patient had severe pruritus.

Generalized LN has been rarely reported in association with trisomia 21 (*Down* syndrome),

Crohn disease, postpartum thyroiditis and amenorrhea [**12**, **13**, **14**]. In our patient no associated disease was determined.

The differential diagnosis of LN are keratosis pilaris, lichen planus, follicular eczema, verru plana, pityriasis rubra pilaris, phrynoderma (vitamin A deficiency), lichen simplex chronicus, prurigo nodularis, psoriasis and papular mucinosis. Histopathological examination of the lesion confirms the diagnosis [11]. Nails and mucous membrane involvement can be seen rarely in LN. Oral LN lesions have been reported in only several case reports [15, 16]. They appear as minute, flat, gray–white papules on the soft palate or white plaques on the tongue and hard palate [15, 16].

Spontaneous resolution of LN can be seen, so treatment may not be required in most cases [3, 10]. However the clinical course of generalized LN is unpredictable, with most patients experiencing spontaneous resolution several years after the onset of disease [17]. The choices of treatment includes systemic and topical corticosteroids, topical pimecrolimus, dinitroclorobenzene, diphenylcyclopropenone immunotherapy, astemizole, itraconazole, antituberculous agents (isoniazide), low-dose cyclosporine, enoxaparine, retinoic acids (acitretine and etretinat), psoralen and ultraviolet A, narrow band ultraviolet B phototherapy and exposure to intense sunlight [4, 6, 7, 10, 11, **17**]. We suggested itraconazole to our patient who had also tinea unguium because it is included in the choices of therapy in LN and her lesions were unresponsive to topical steroid. We do not have any idea of the treatment efficacy because the patient was lost to follow up.

We present this case because generalized lichen nitidus is a rare variant of the disease and also oral involvement is seen very rarely. We suggest that the patients with generalized LN should be examined for oral involvement.

References

- Arizaga AT, Gaughan MD, Bang RH. Generalized lichen nitidus. Clin Exp Dermatol 2002; 27: 115-117. PMID: 11952701
- 2. Nakamizo S, Kabashima K, Matsuyoshi N, Takahashi K, Miyachi Y. Generalized lichen nitidus successfully treated with narrowband UVB phototherapy. Eur J Dermatol 2010; 20: 816-817. PMID: 20937589
- Mehta V, Balachandran C. Generalized lichen nitidus in childhood. Indian J Dermatol 2008; 53: 221-222. PMID: 19882045

J Turk Acad Dermatol 2013; 7 (4): 1374c3.

http://www.jtad.org/2013/4/jtad1374c3.pdf

- Rallis E, Verros C, Moussatou V, Sambaziotis D, Papadakis P. Generalized purpuric lichen nitidus. Report of a case and review of the literature. Dermatol Online J 2007; 13: 5. PMID: 17498424
- Park JH, Choi YL, Kim WS, Lee DY, Yang JM, Lee ES, Lee JH. Treatment of generalized lichen nitidus with narrowband ultraviolet B. J Am Acad Dermatol 2006; 54: 545-546. PMID: 16488316
- Do MO, Kim MJ, Kim SH, Myung KB, Choi YW. Generalized lichen nitidus successfully treated with narrow-band UVB phototherapy: two cases report. J Korean Med Sci 2007; 22: 163-166. PMID: 17297274
- Kim YC, Shim SD. Two cases of generalized lichen nitidus treated successfully with narrow-band UV-B phototherapy. Int J Dermatol 2006; 45: 615-617. PMID: 16700804
- Chen W, Schramm M, Zouboulis CC. Generalized lichen nitidus. J Am Acad Dermatol 1997; 36: 630-631. PMID: 9092753
- Di Lernia V, Piana S, Ricci C. Lichen planus appearing subsequent to generalized lichen nitidus in a child. Pediatr Dermatol 2007; 24: 453-455. PMID: 17845194
- Kubota Y, Kiryu H, Nakayama J. Generalized lichen nitidus successfully treated with antituberculous agents. Br J Dermatol 2002; 146: 1081-1083. PMID: 12072083.

- Farshi S, Mansouri P. Letter: Generalized lichen nitidus successfully treated with pimecrolimus 1 percent cream. Dermatol Online J 2011; 17: 11. PMID: 21810396
- Henry M, Metry DW. Generalized lichen nitidus, with perioral and perinasal accentuation, in association with Down syndrome. Pediatr Dermatol 2009; 26: 109-111. PMID: 19250429
- 13. Shan SJ, Chen J, Zhang L, Meng Z, Guo Y, Wei H, Chen HD. Generalized lichen nitidus associated with postpartum thyroiditis. Eur J Dermatol 2011; 21: 614-616. PMID: 21659072
- Laxmisha C, Thappa DM. Generalized lichen nitidus with Down syndrome. J Eur Acad Dermatol Venereol 2006; 20: 1156-1157. PMID: 16987290
- Shiohara T, Kano Y. Lichen Planus and Lichenoid Dermatoses. In: Dermatology. Eds. Bolognia JL, Jorizzo JL, Rapini RP. 2nd ed. St.Louis, Mosby; 2008; 159-180.
- Bettoli V, De Padova MP, Corazza M, Virgili A. Generalized lichen nitidus with oral and nail involvement in a child. Dermatology 1997; 194: 367-369. PMID: 9252761
- Al-Mutairi N, Hassanein A, Nour-Eldin O, Arun J. Generalized lichen nitidus. Pediatr Dermatol 2005; 22: 158-160. PMID: 15804308